Traitements mini-invasifs

Sclérothérapie

- Destruction de l'épithélium pariétal kystique
- **Bean** 1981
- Ethanol absolu de 95% à 99%.
- Polyvidone iodée à 10%.



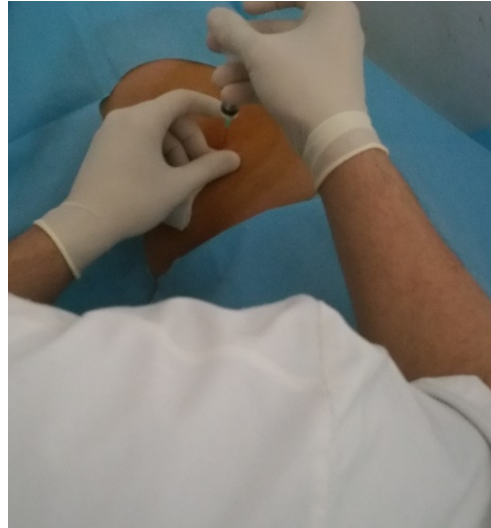

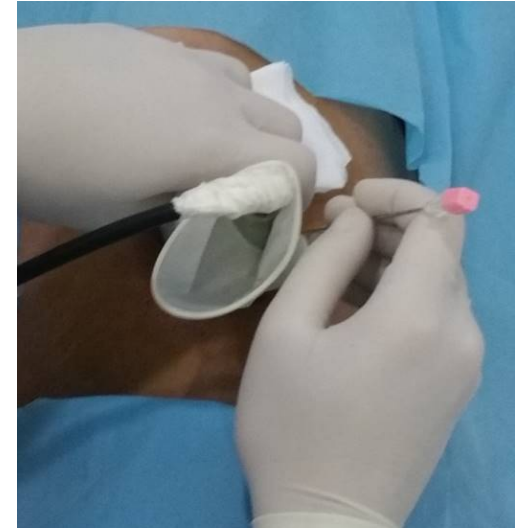

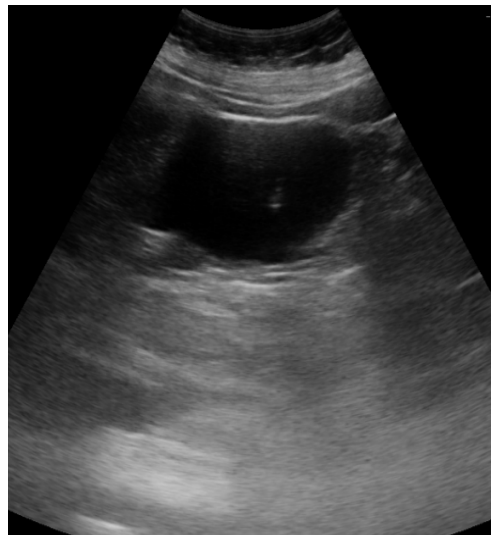

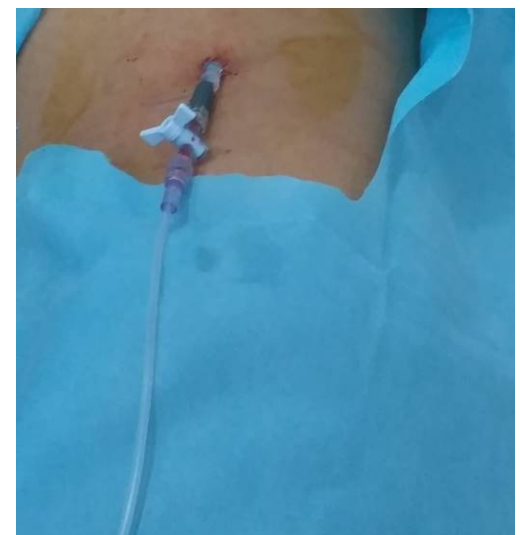

Traitement mini-invasif

Radiofréquence





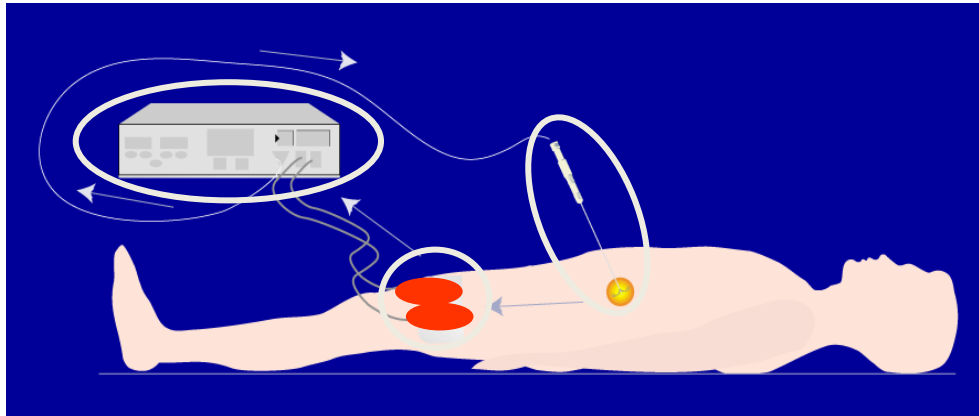

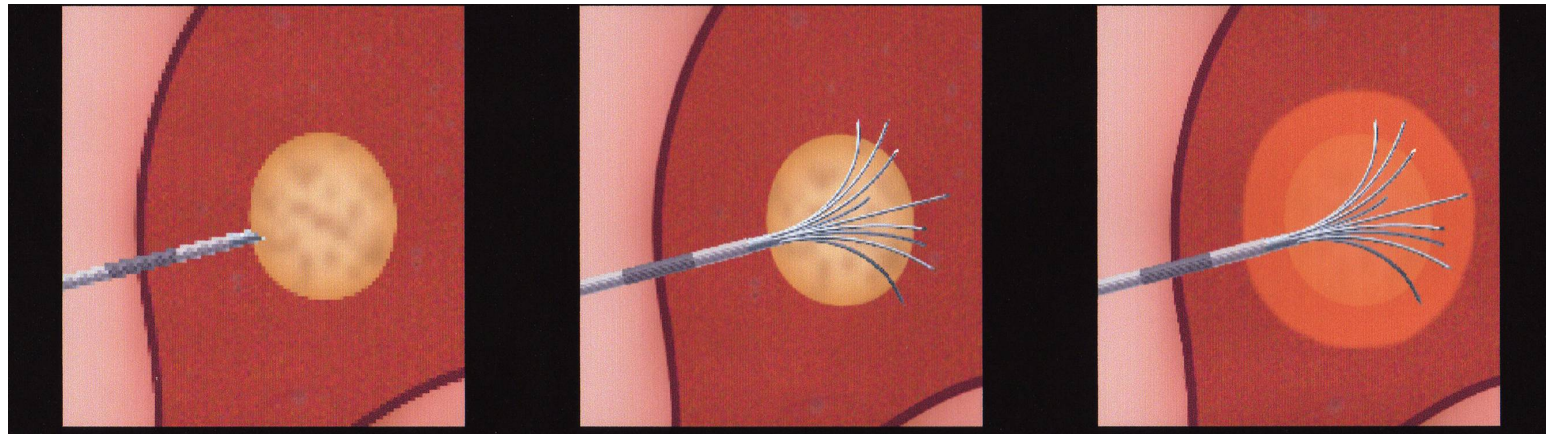

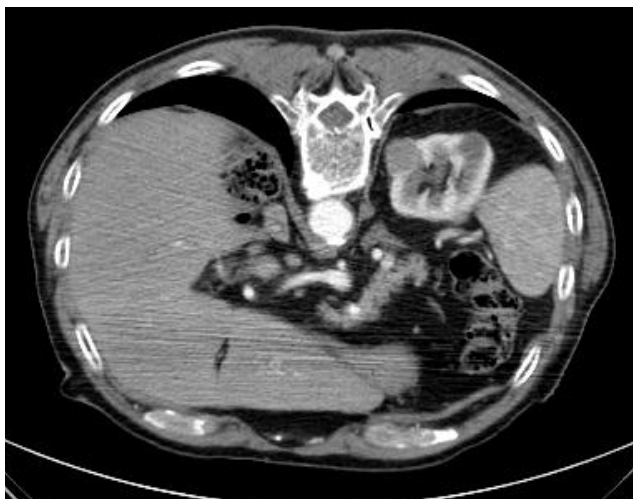

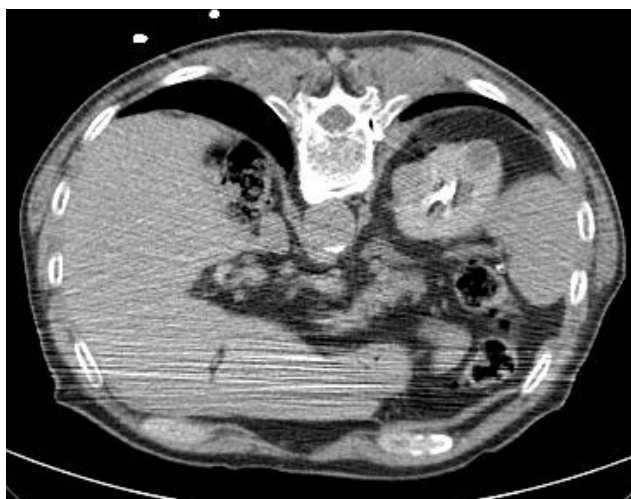

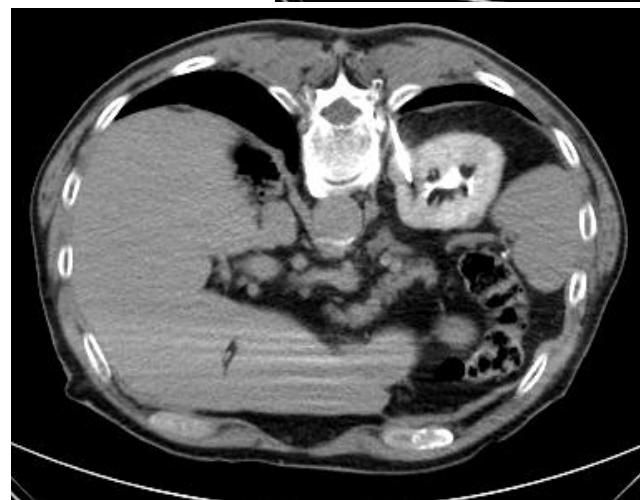

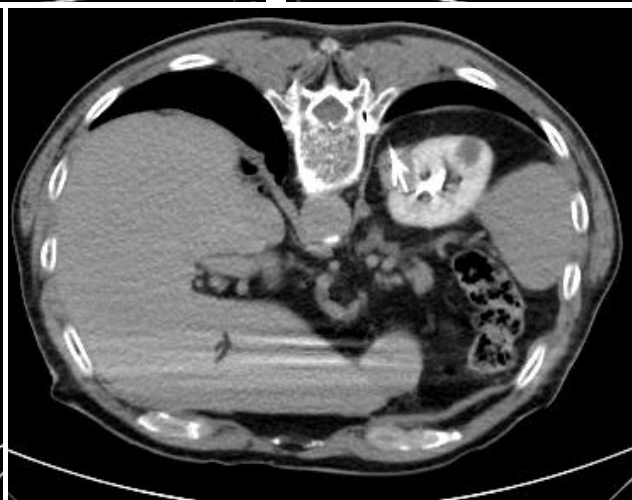

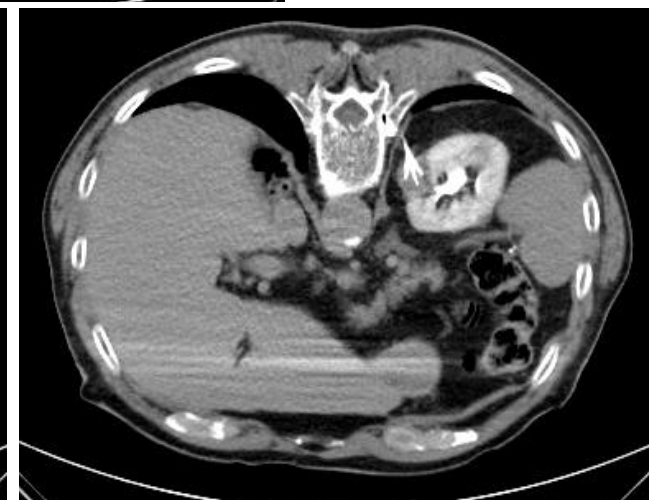

Références :

- Classification de Bosniak Mode d'emploi – Limites et CAT , O Hélénon, S Merran et coll.
- Israel GM, Bosniak MA. How I do it: evaluating renal masses. Radiology. 2005;236 (2): 441-50.
doi:10.1148/radiol.2362040218.
- Imagerie TDM et IRM des carcinomes papillaires du rein - C. Couvidat
- CCAFU Recommendations 2013-2016: Renal cancer