Masses rénales



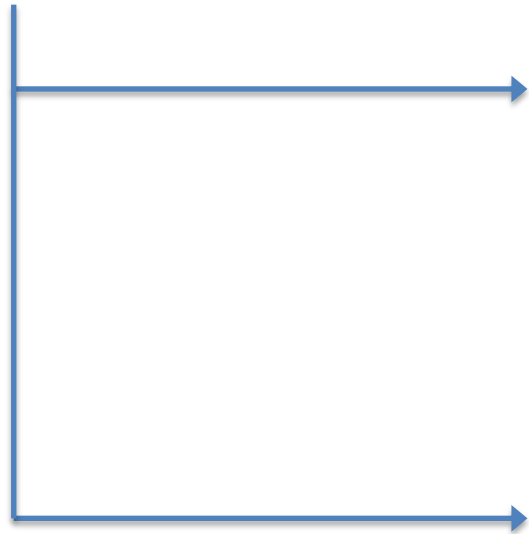

Masses kystiques

Masses Solides

Aspect typique

Hétérogène (Double composante) :

- Tissulaire hypervascularisée (**réhaussement** précoce et intense).
- Nécrotique avasculaire (**plages hypodenses**).



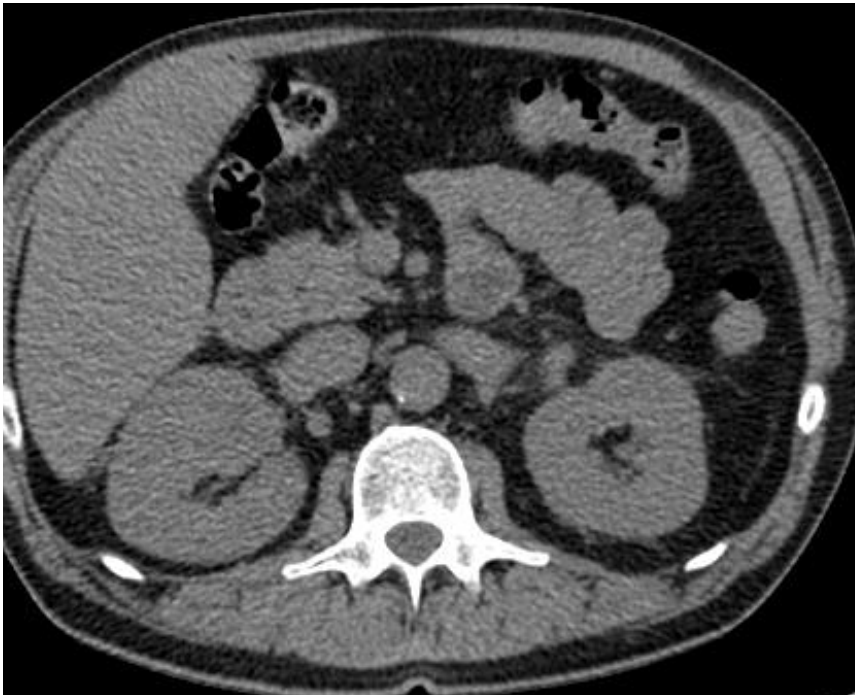

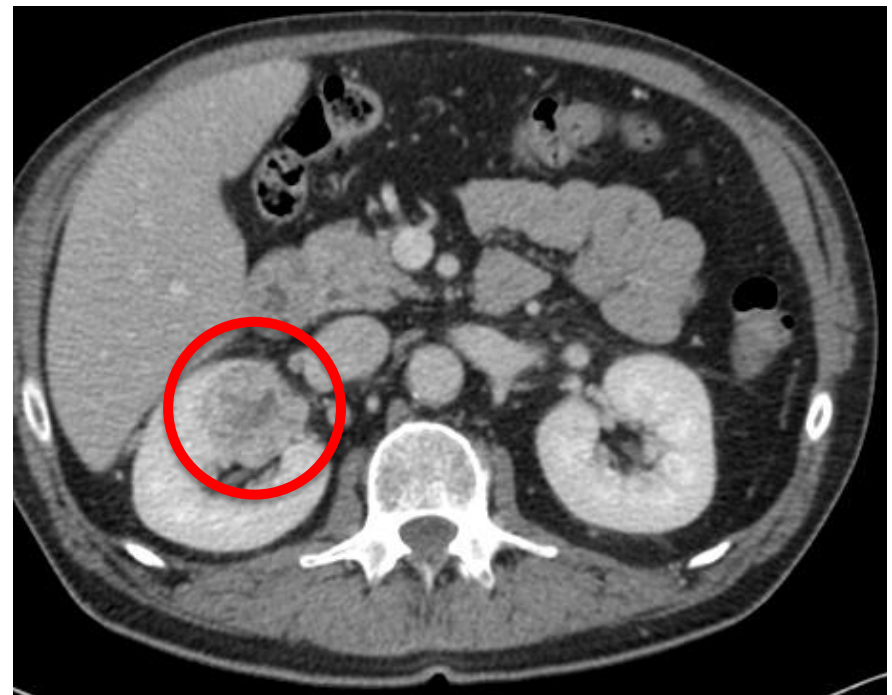

Aspects atypiques

- Hypovasculaire (rehaussement faible).



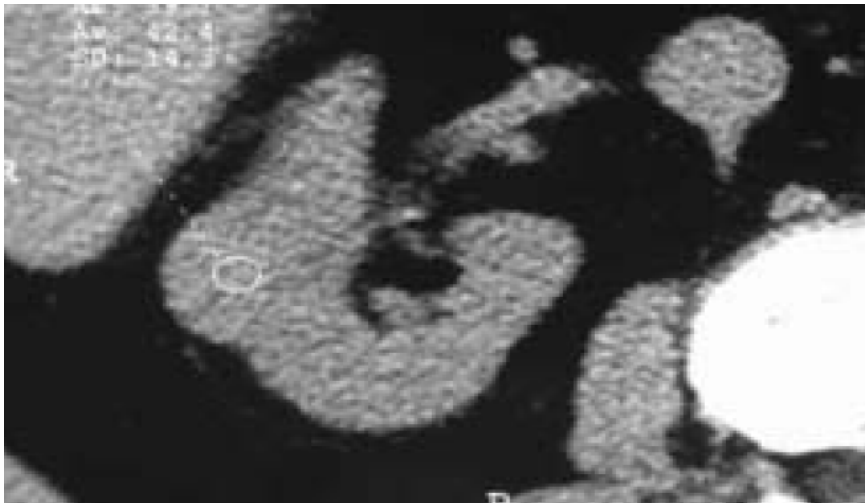

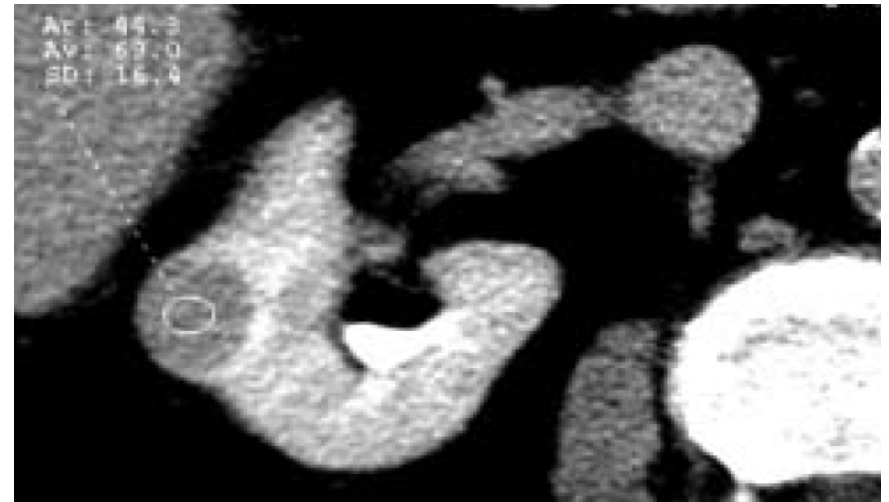

Aspects atypiques

- Totalelement **nécrosée** (pas de rehaussement).



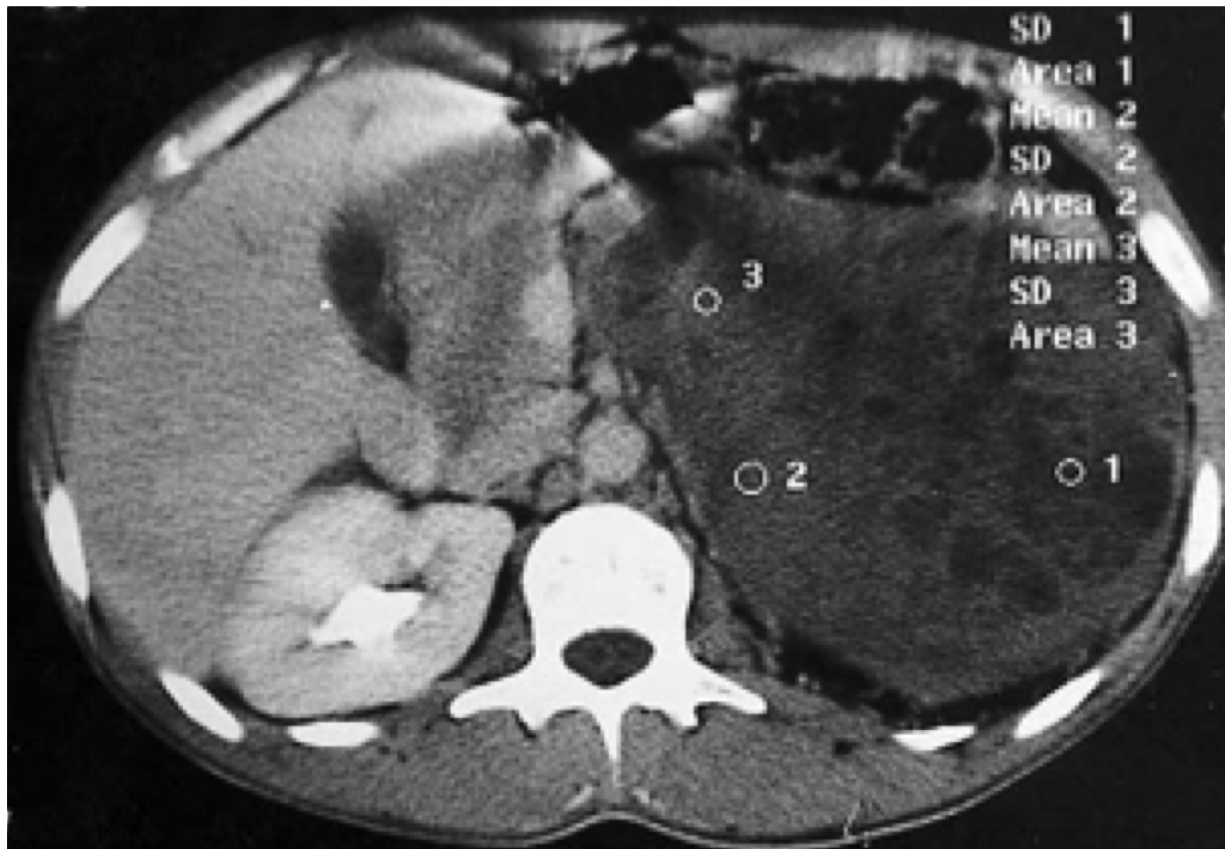

Aspects atypiques

- Densité grasseuse : Angiomyolipome +++



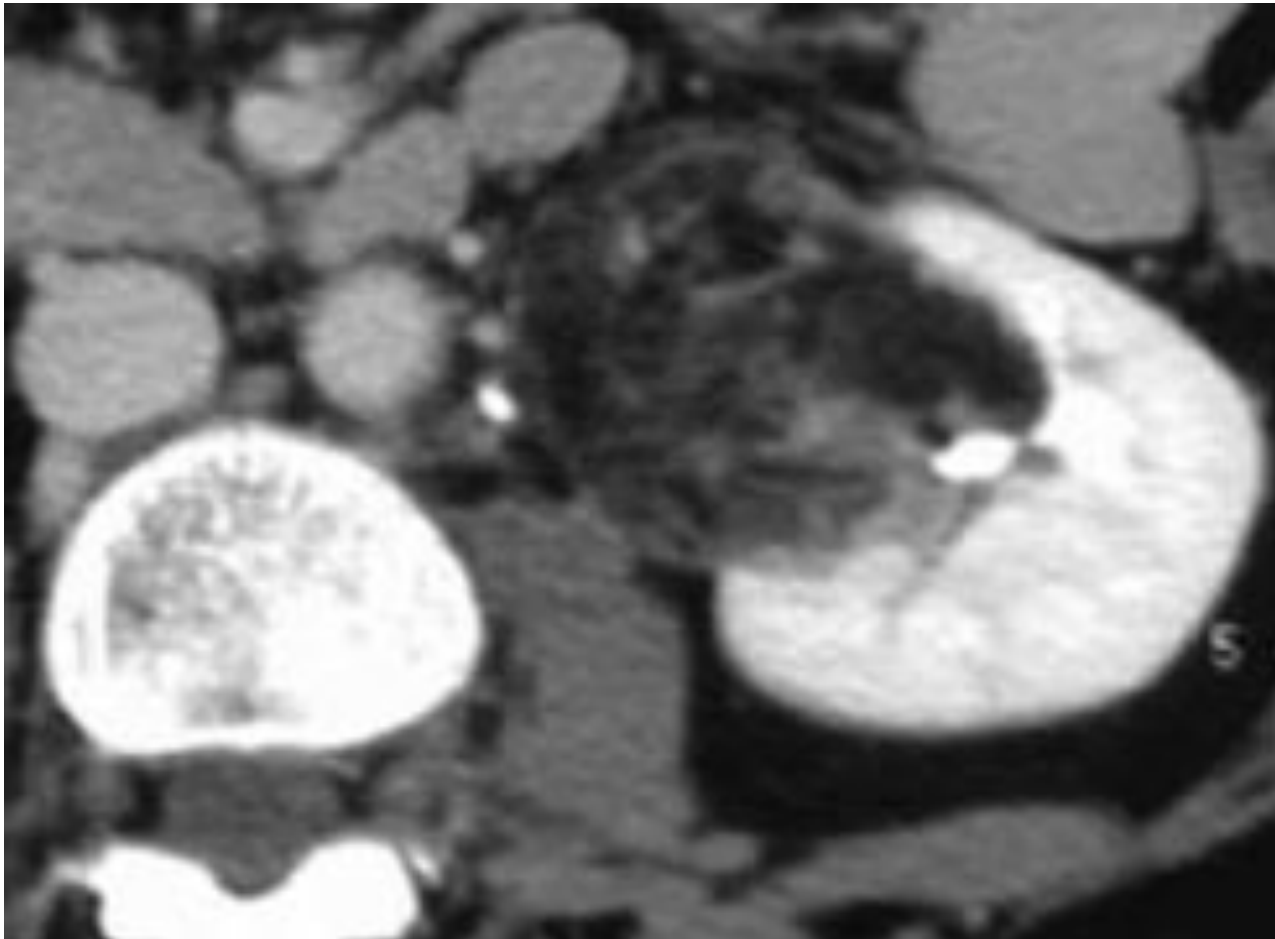

Cicatrice centrale en forme d'étoile => penser à l'oncocytome****

