

LES TRAUMATISMES OCULAIRES



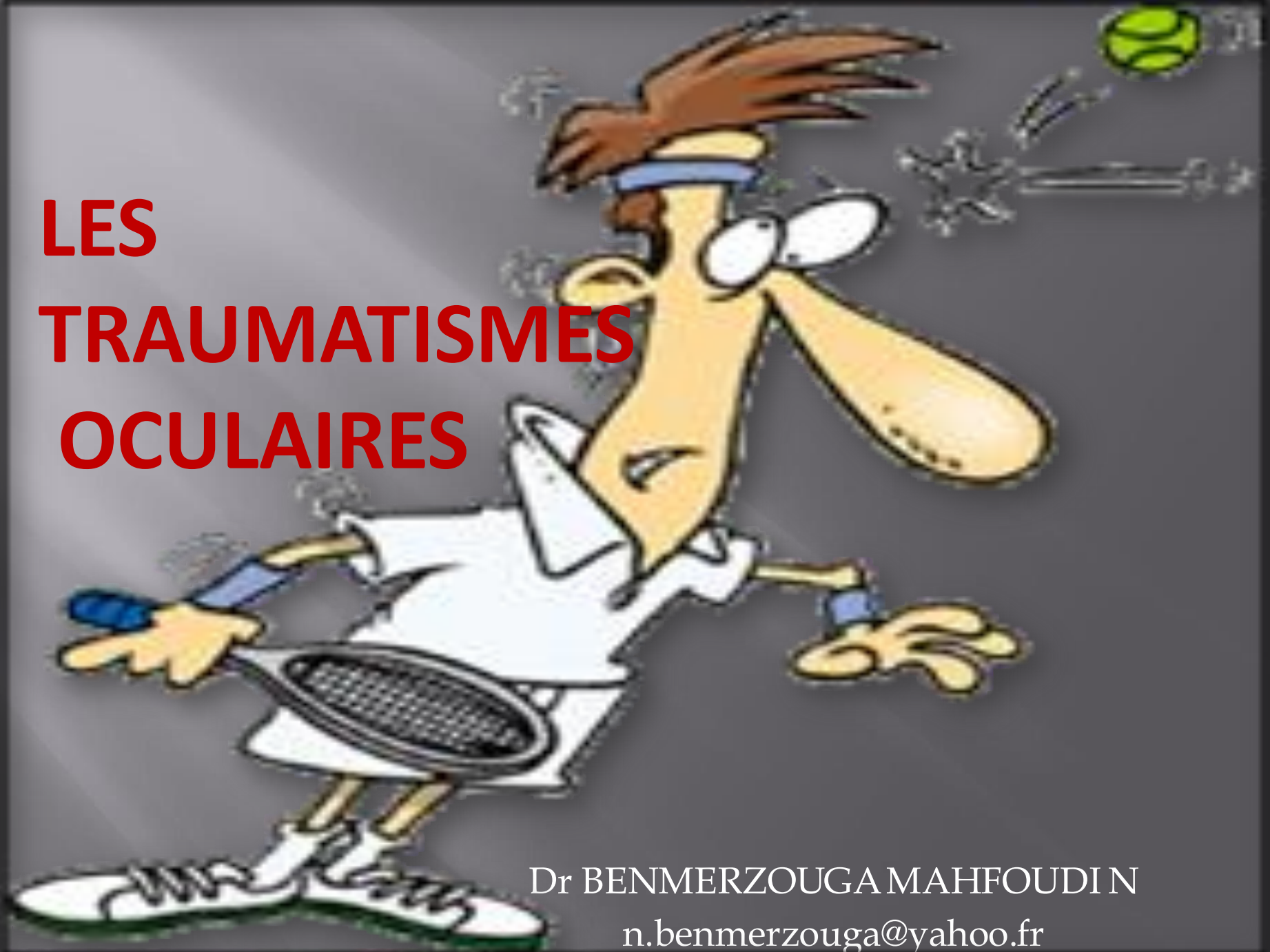

Dr BENMERZOUGA MAHFOUDIN

n.benmerzouga@yahoo.fr

OBJECTIFS DU COURS

- RECONNAITRE UN TRAUMATISME
- ELIMINER LES AUTRES ETIOLOGIES D'ORD
- RECHERCHER UN CORPS ETRANGER
INTRAOCULAIRE SYSTEMATIQUEMENT
- ESTIMER LA GRAVITE DU TRAUMATISME
- CONNAITRE LES MESURES D'URGENCE DE
PRISE EN CHARGE D'UN TRAUMATISME
OCULAIRE

PLAN

- I. INTRODUCTION
- II. TRAUMATISME CONTUSIF
- III. TRAUMATISME
PERFORANT
- IV. CEIO
- V. BRULURES CHIMIQUES

PLAN

- I. **INTRODUCTION**
- II. TRAUMATISME CONTUSIF
- III. TRAUMATISME
PERFORANT
- IV. CEIO
- V. BRULURES CHIMIQUES



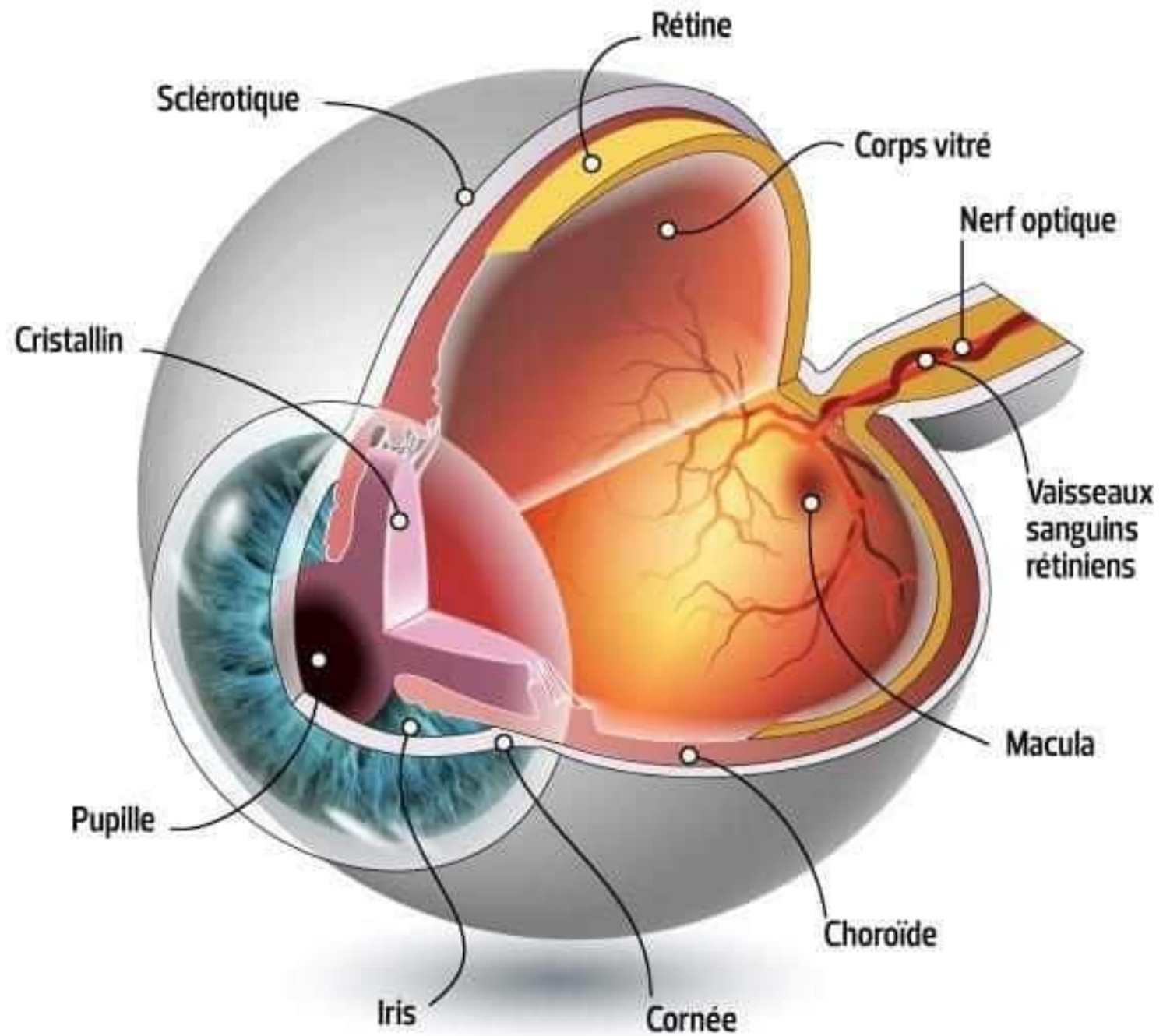

PLAN

- I. INTRODUCTION
- II. **TRAUMATISME CONTUSIF**
- III. TRAUMATISME
PERFORANT
- IV. CEIO
- V. BRULURES CHIMIQUES

HEMORRAGIE SOUS CONJONCTIVALE



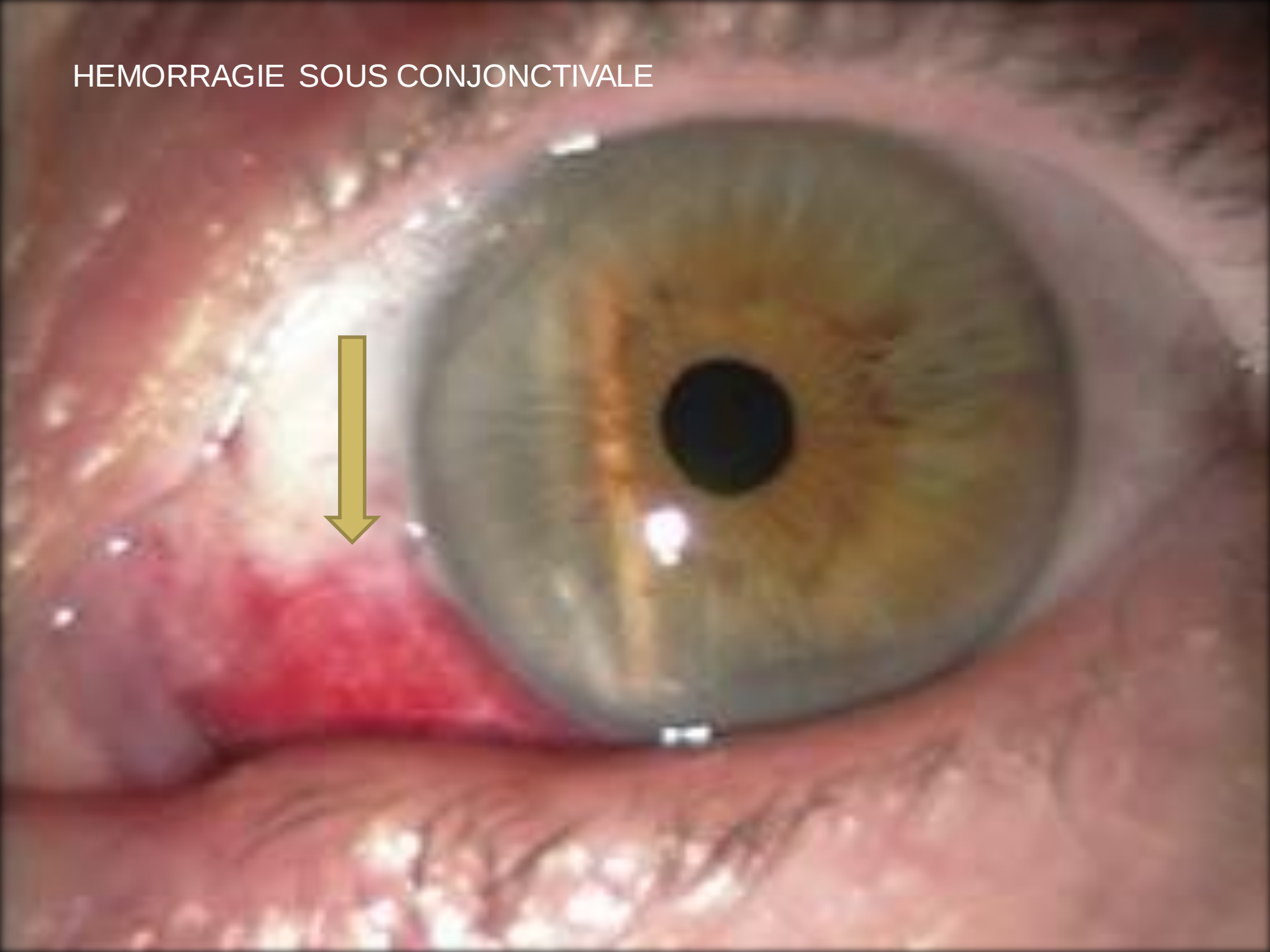

HEMORRAGIE SOUS CONJONCTIVALE



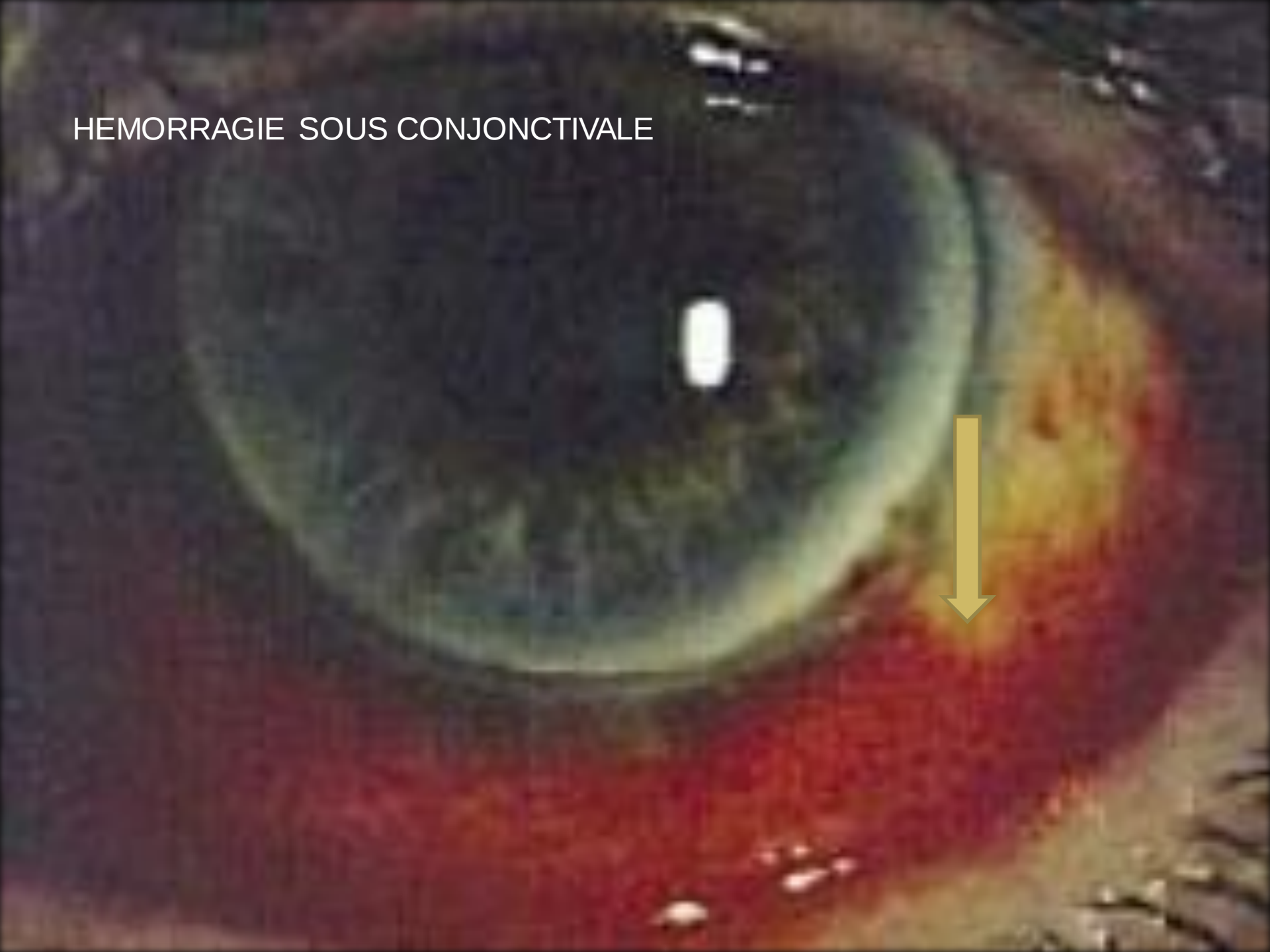

ULCERATION CORNEENNE



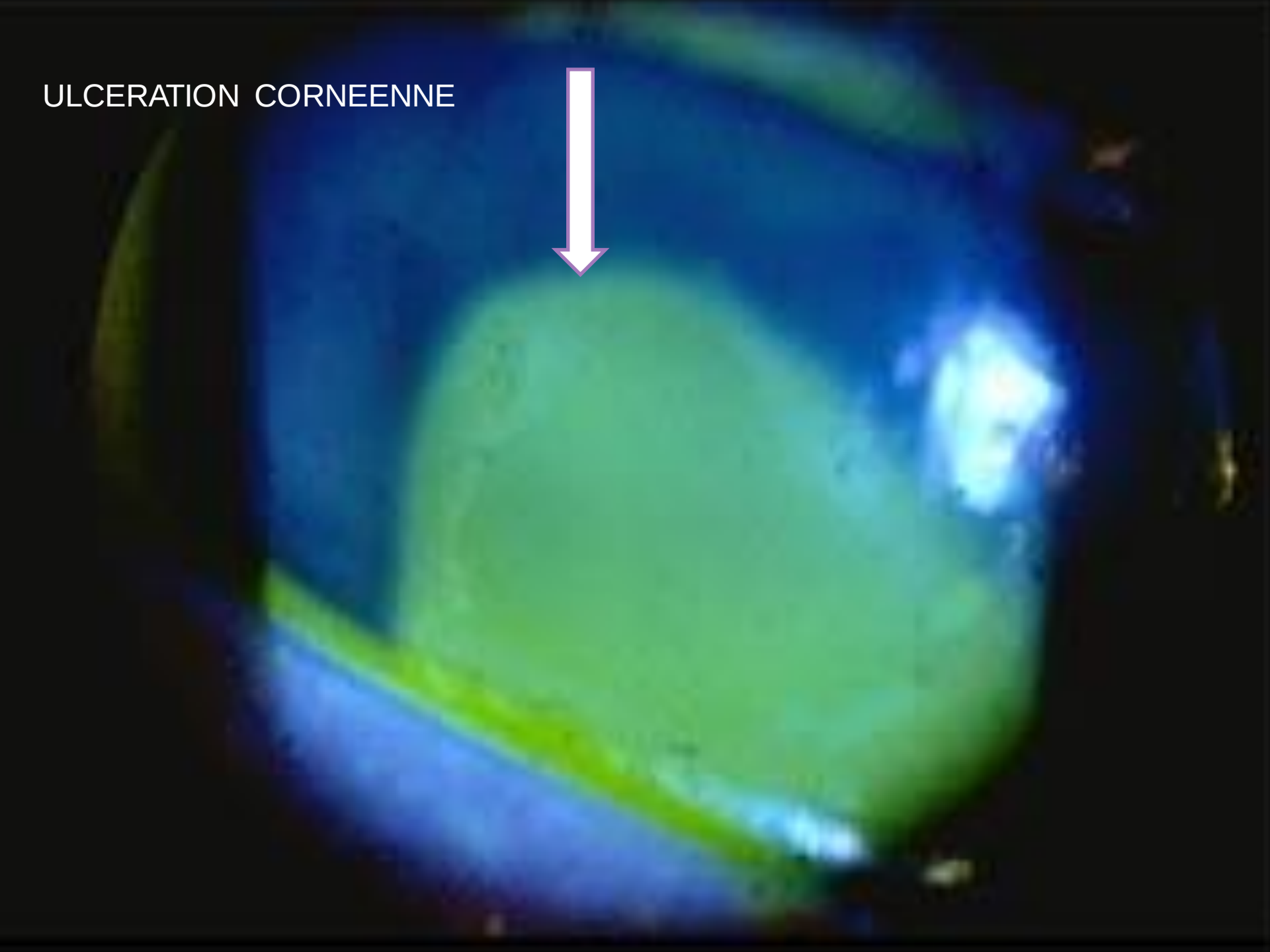

ULCERATION CORNEENNE



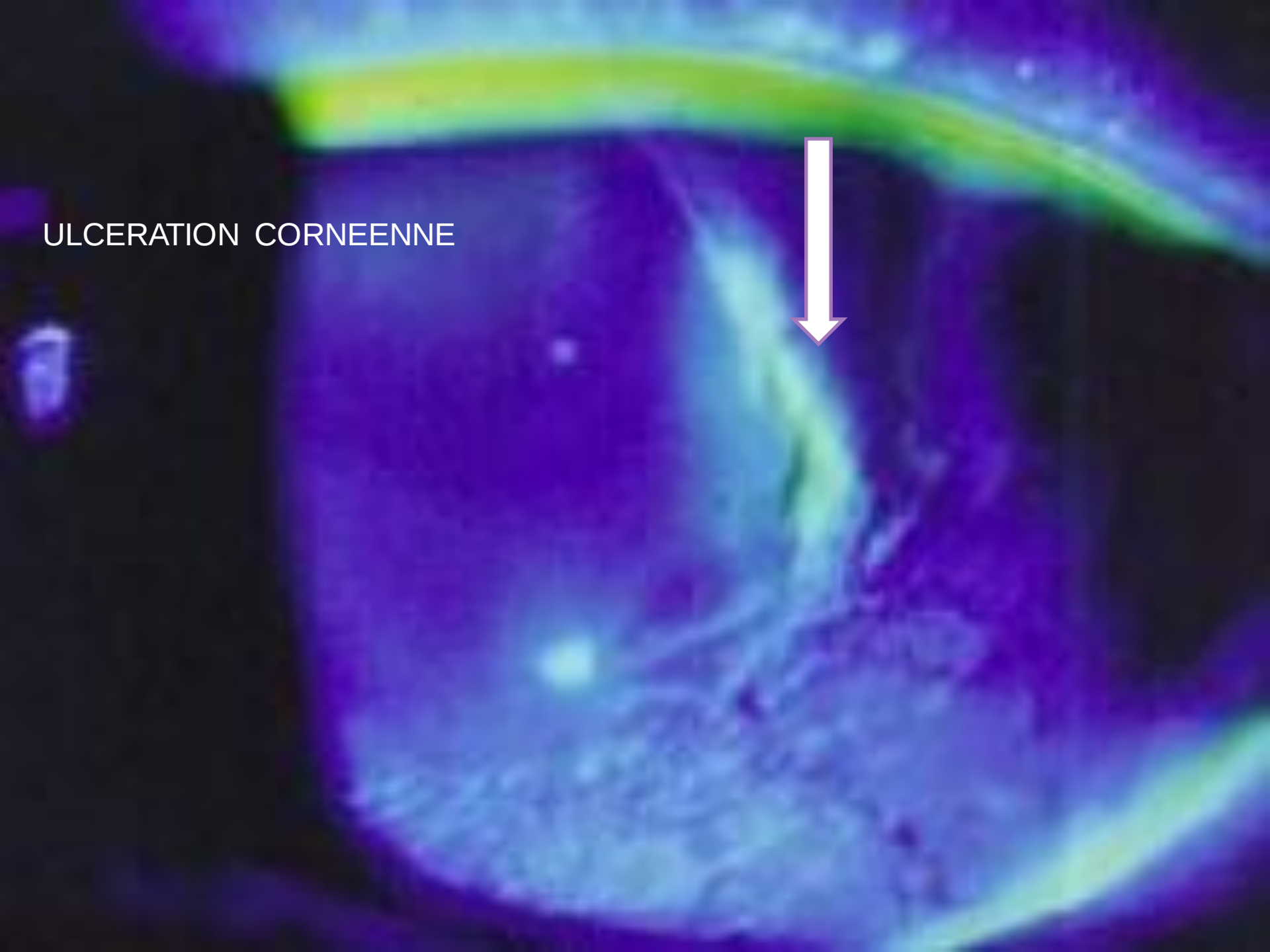

HYPHEMA



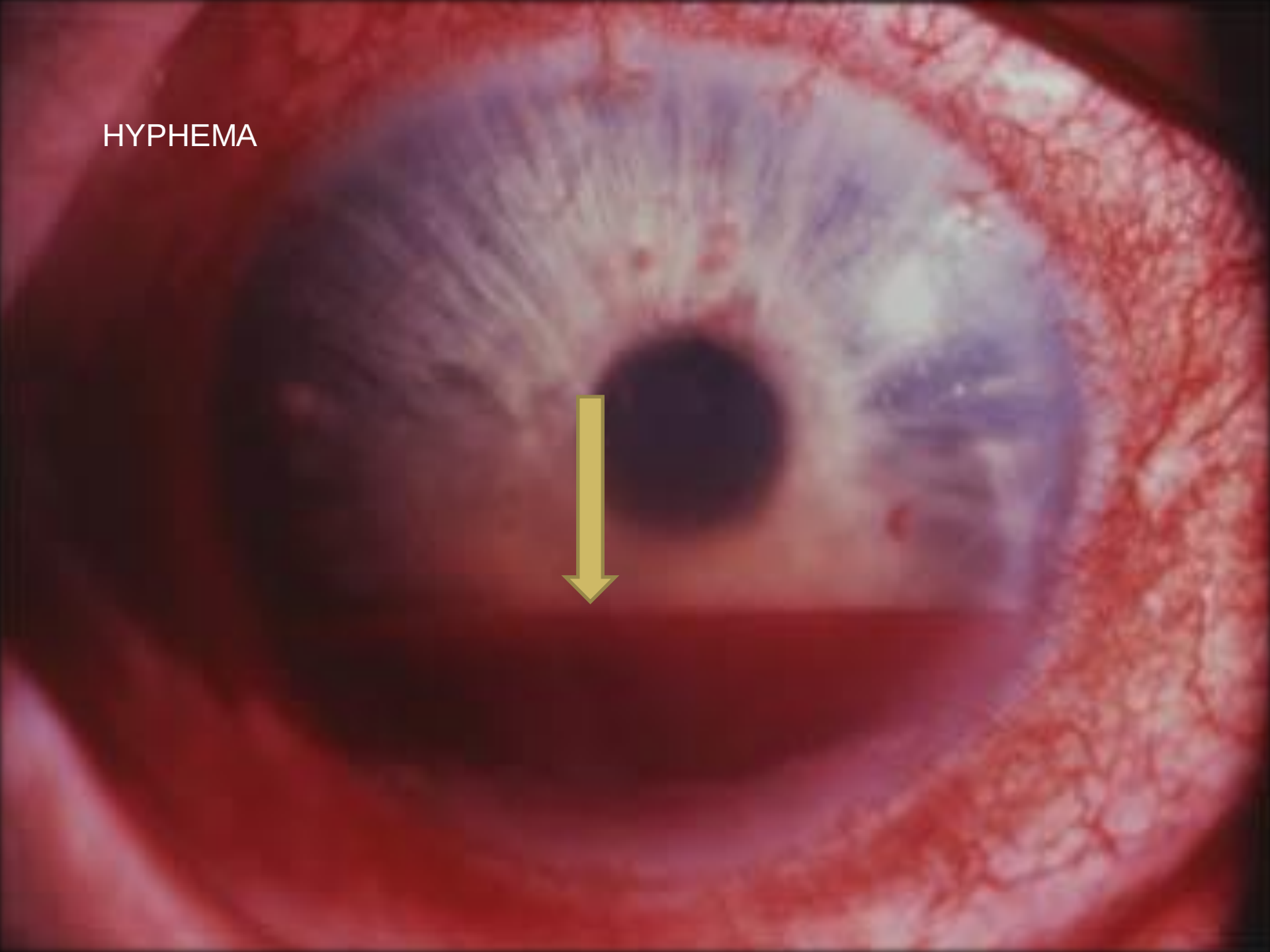

HEMATOCORNEE



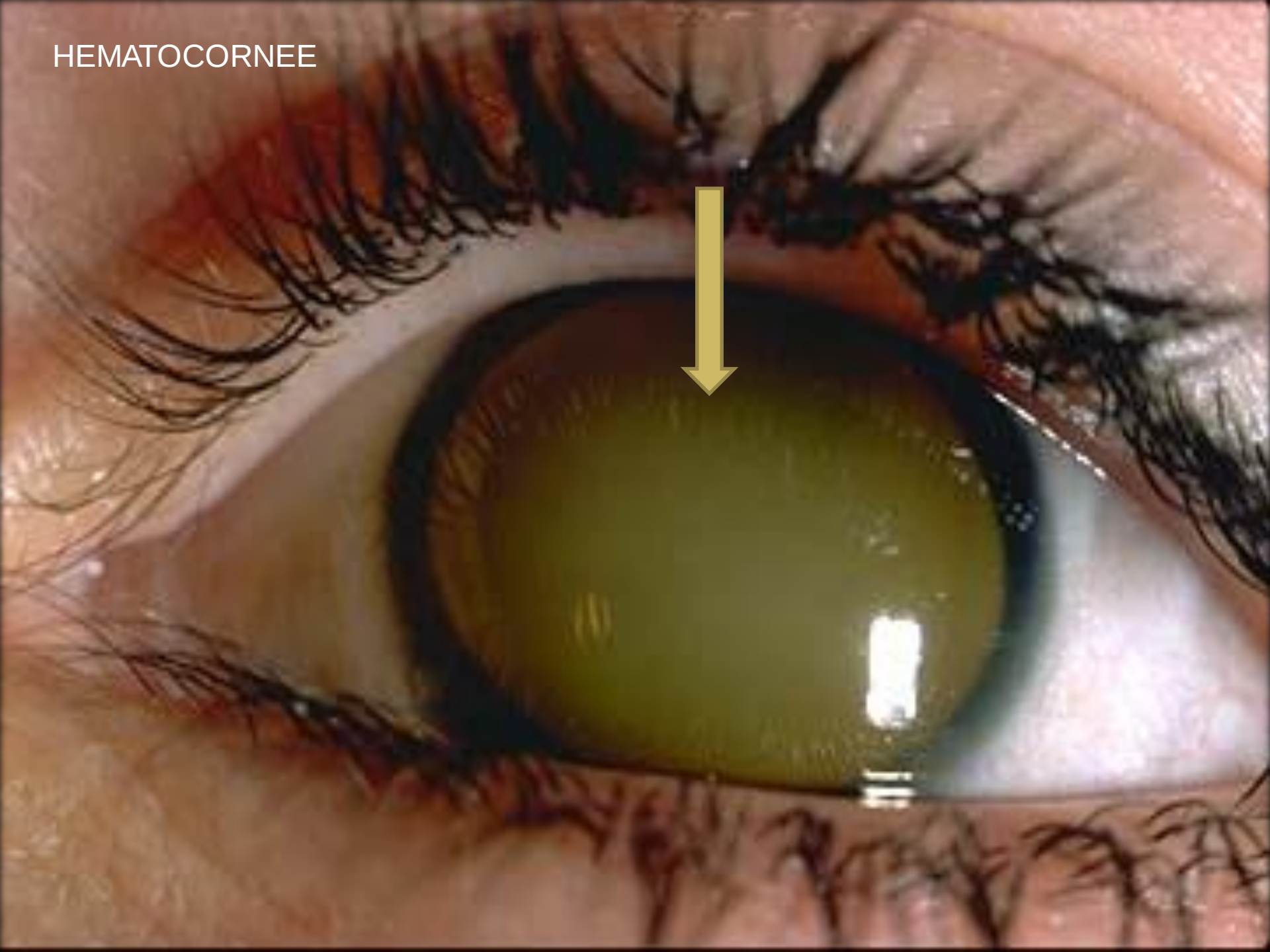

IRIDODIALYSE



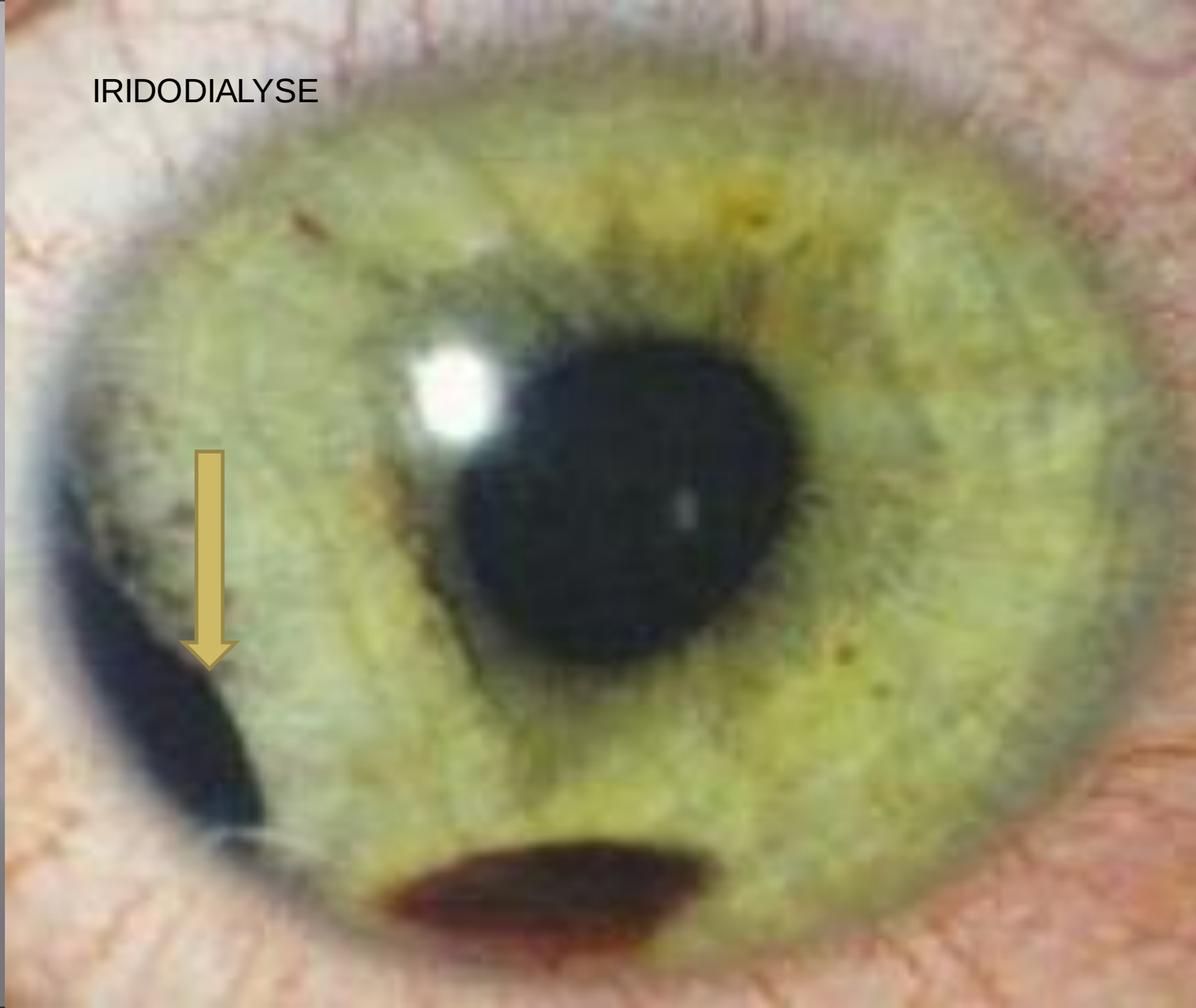

CATARACTE POST TRAUMATIQUE



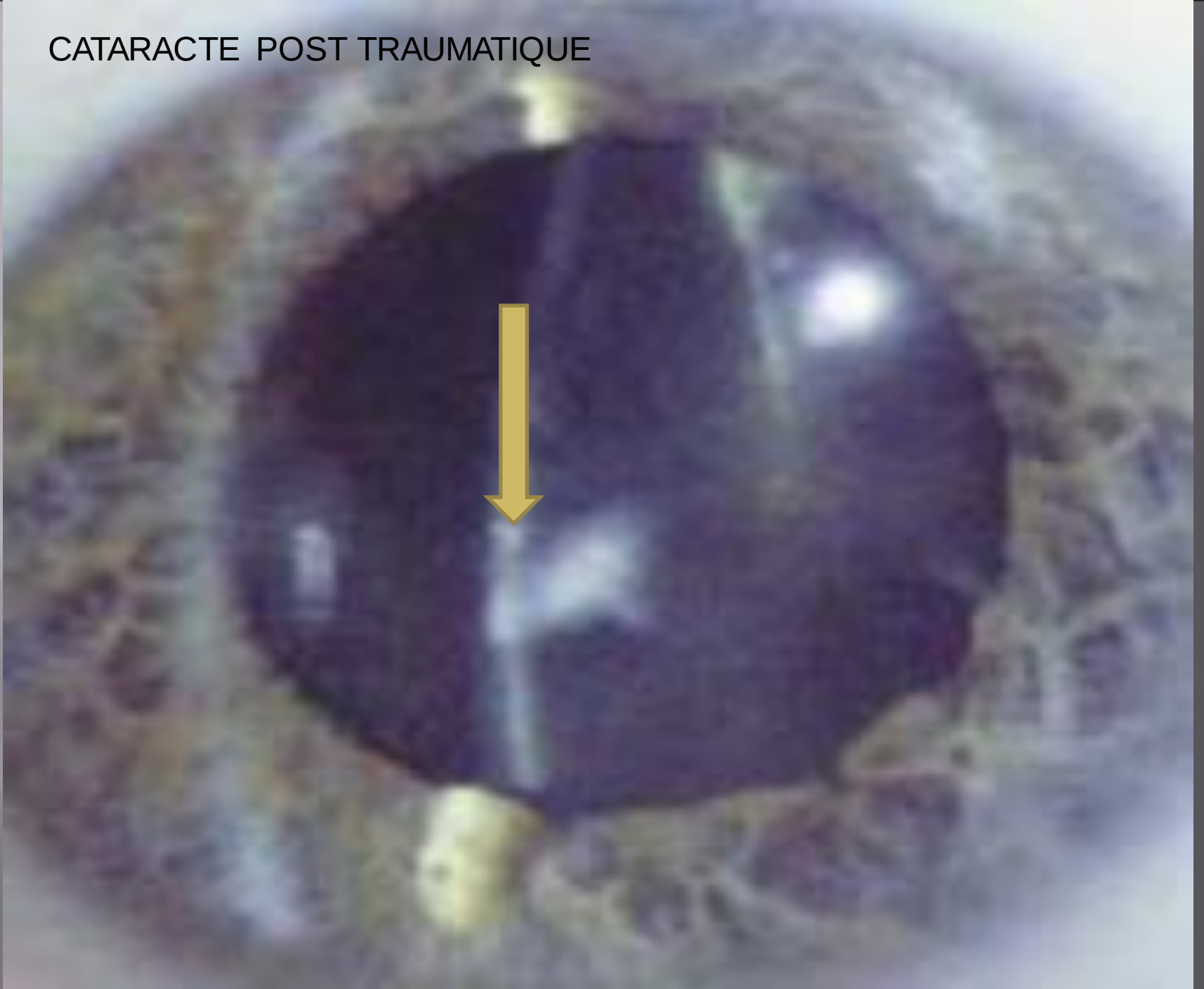

LUXATION ANTERIEURE
D'UNE CATARACTE POST TRAUMATIQUE



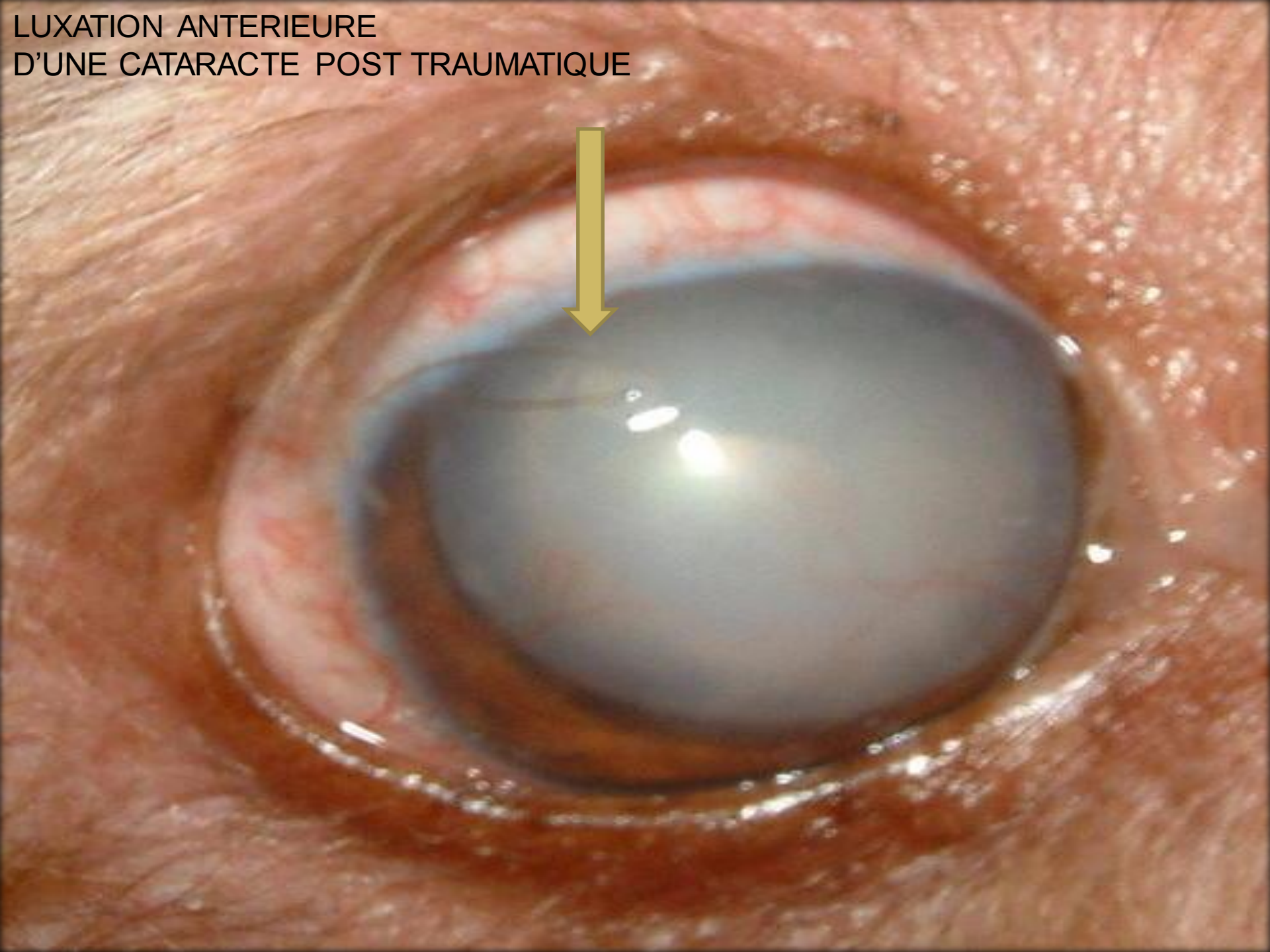

TROU MACULAIRE

PLAN

- I. INTRODUCTION
- II. TRAUMATISME CONTUSIF
- III. **TRAUMATISME
PERFORANT**
- IV. CEIO
- V. BRULURES CHIMIQUES



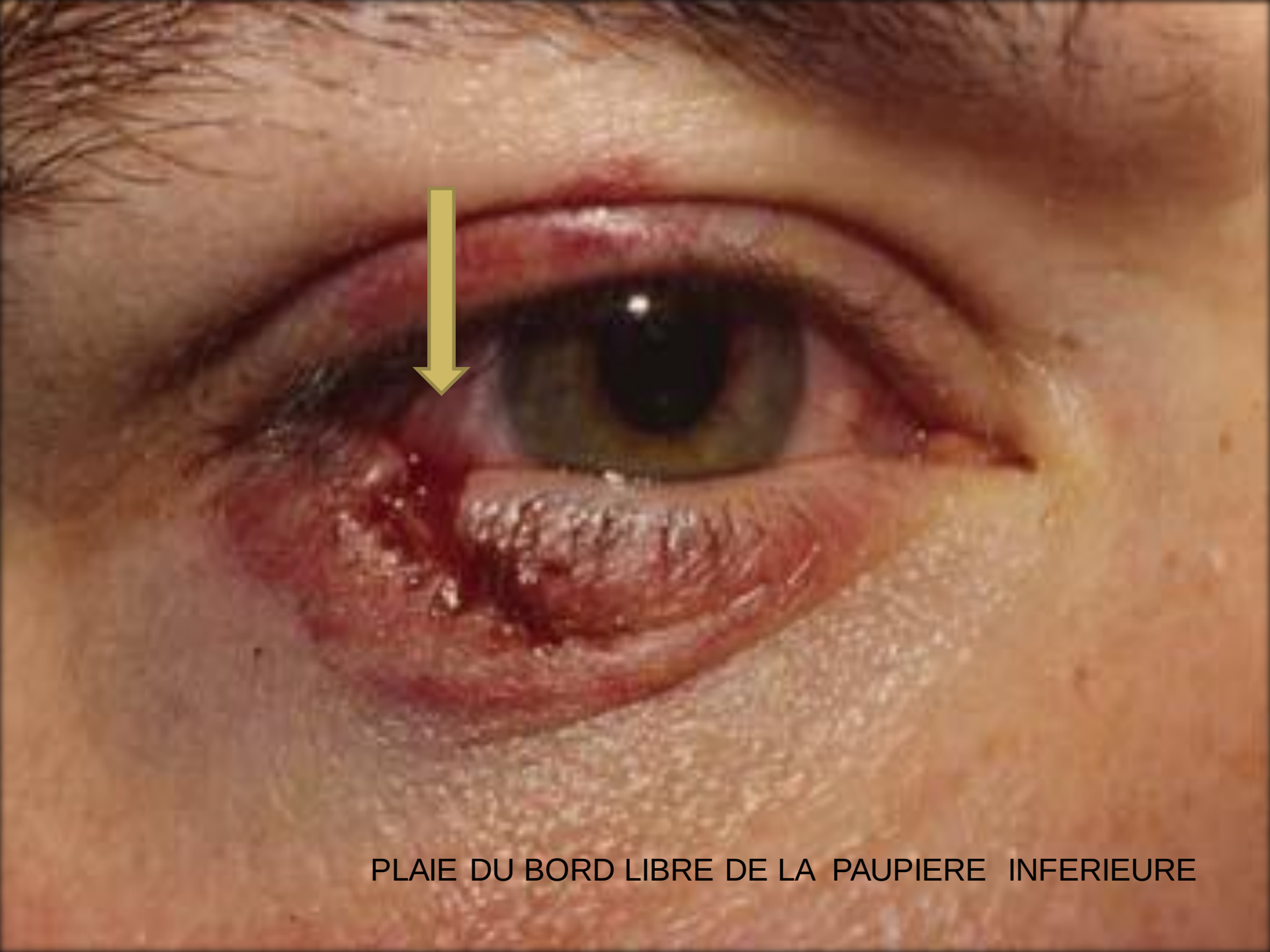

PLAIE DU BORD LIBRE DE LA PAUPIERE INFERIEURE



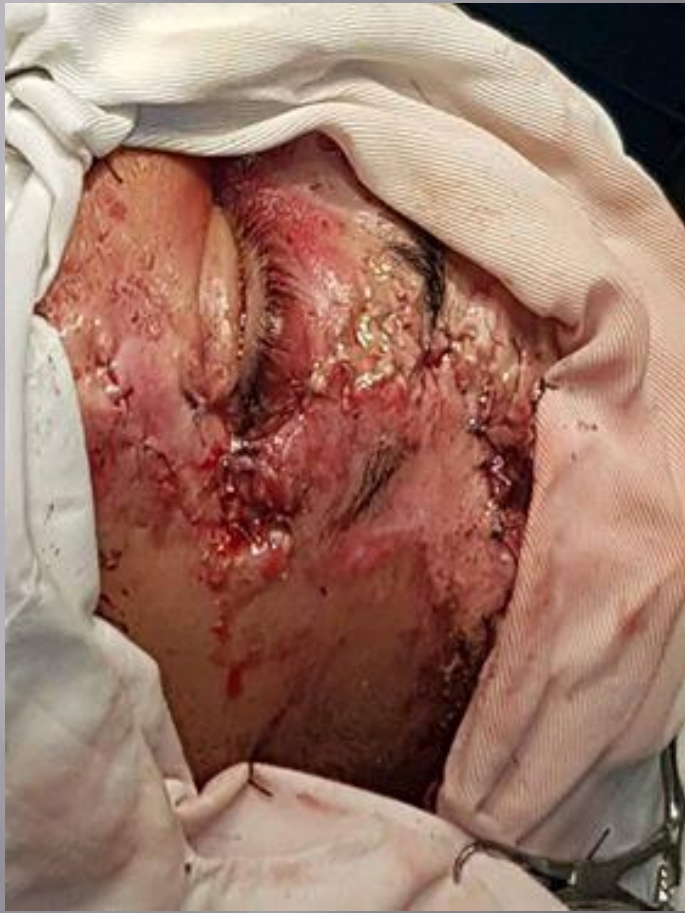

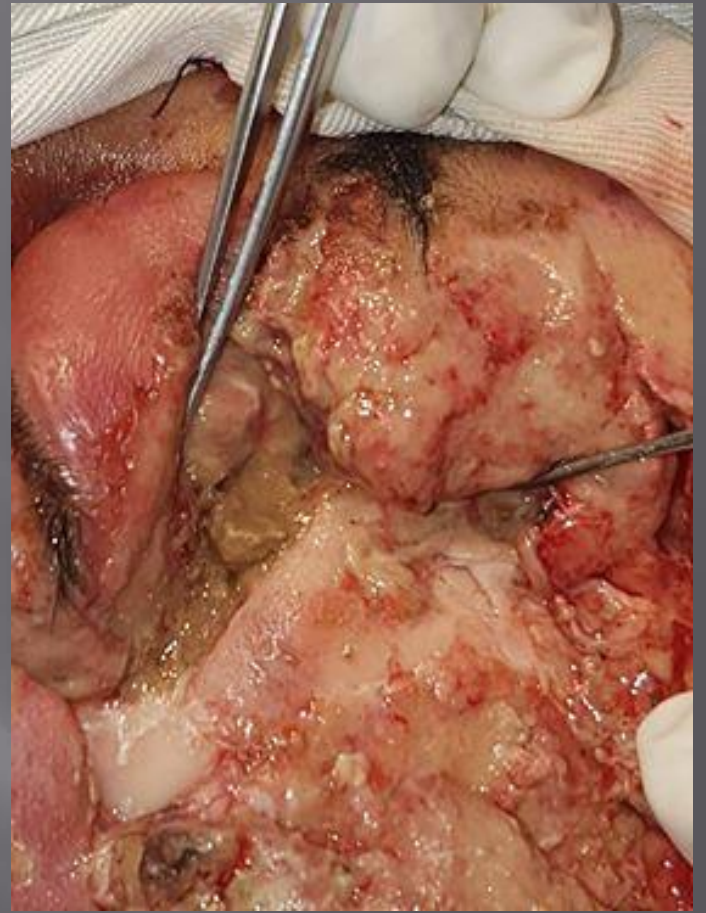

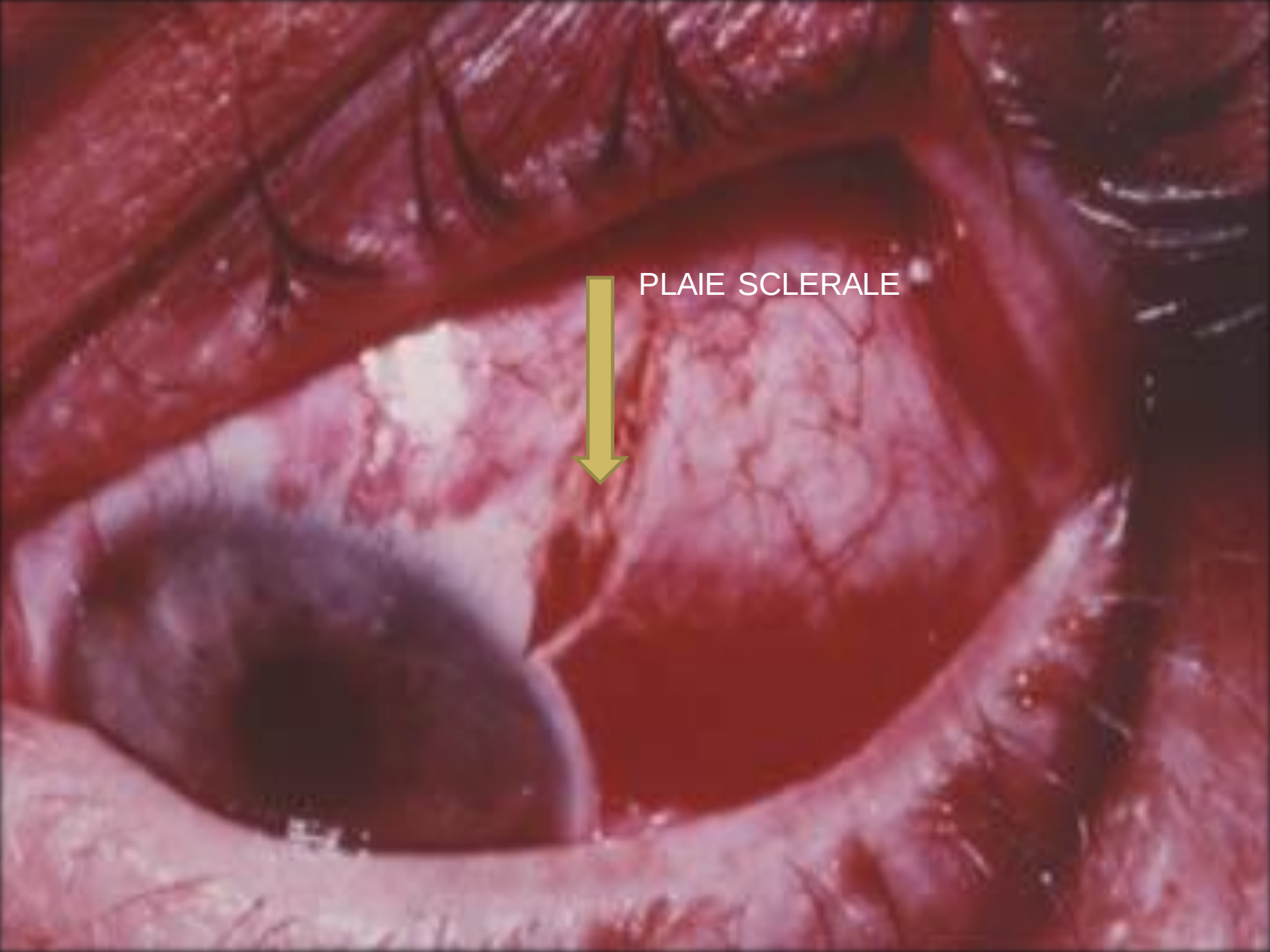

PLAIE SCLERALE





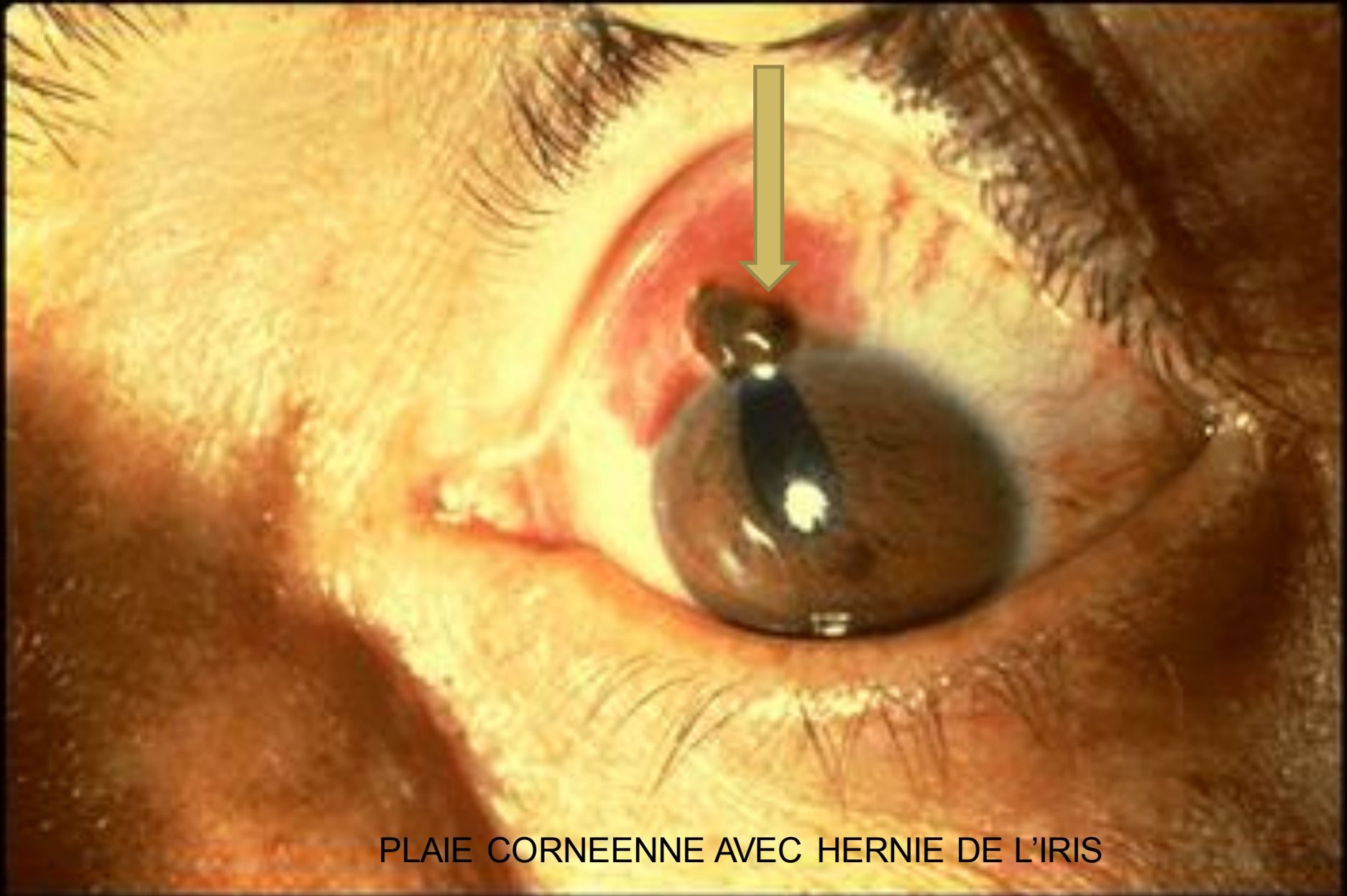

PLAIE CORNEENNE AVEC HERNIE DE L'IRIS

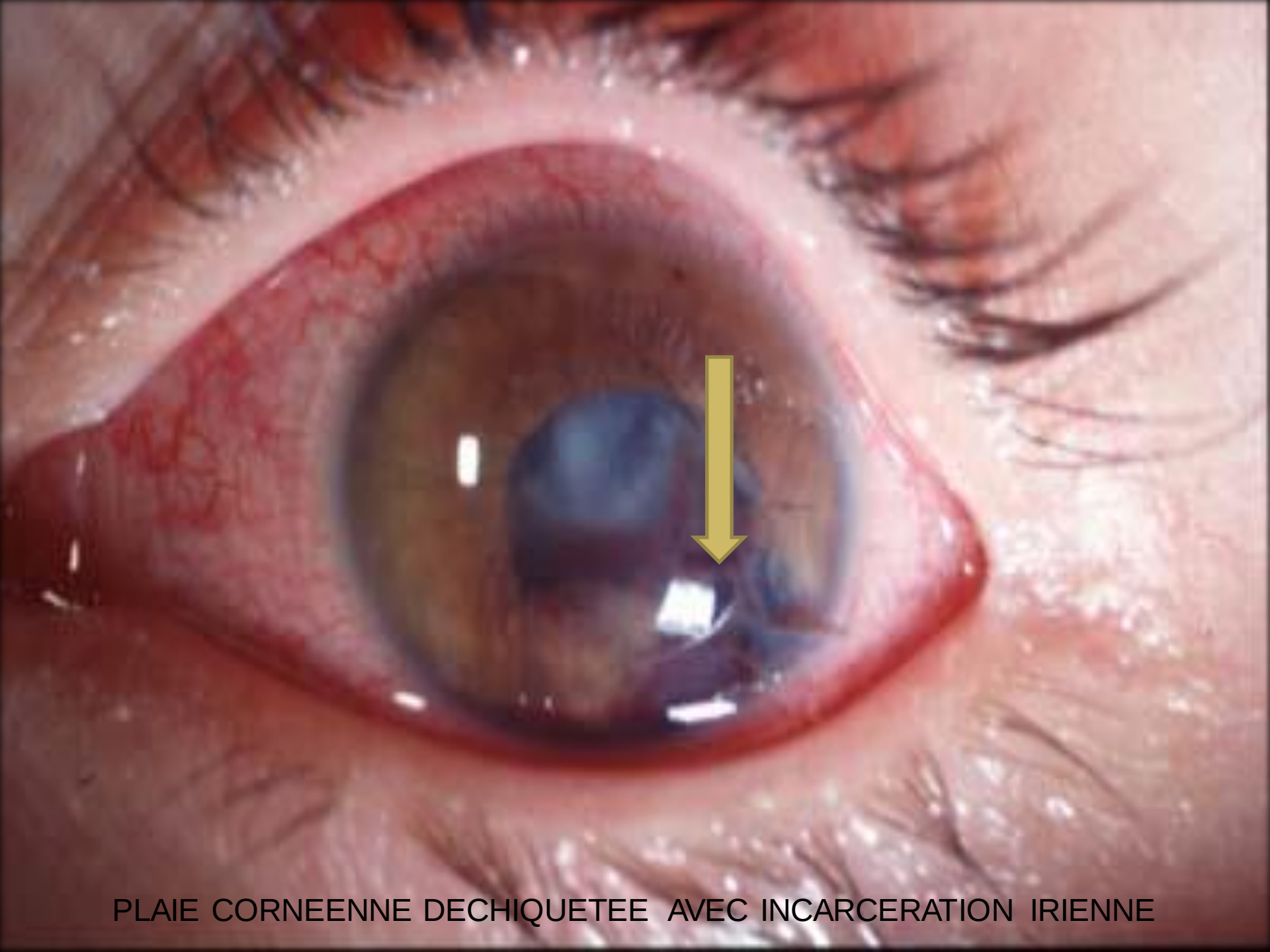

PLAIE CORNEENNE DECHIQUETEE AVEC INCARCERATION IRIENNE

CATARCTE POST TRAUMATIQUE DISCISEE



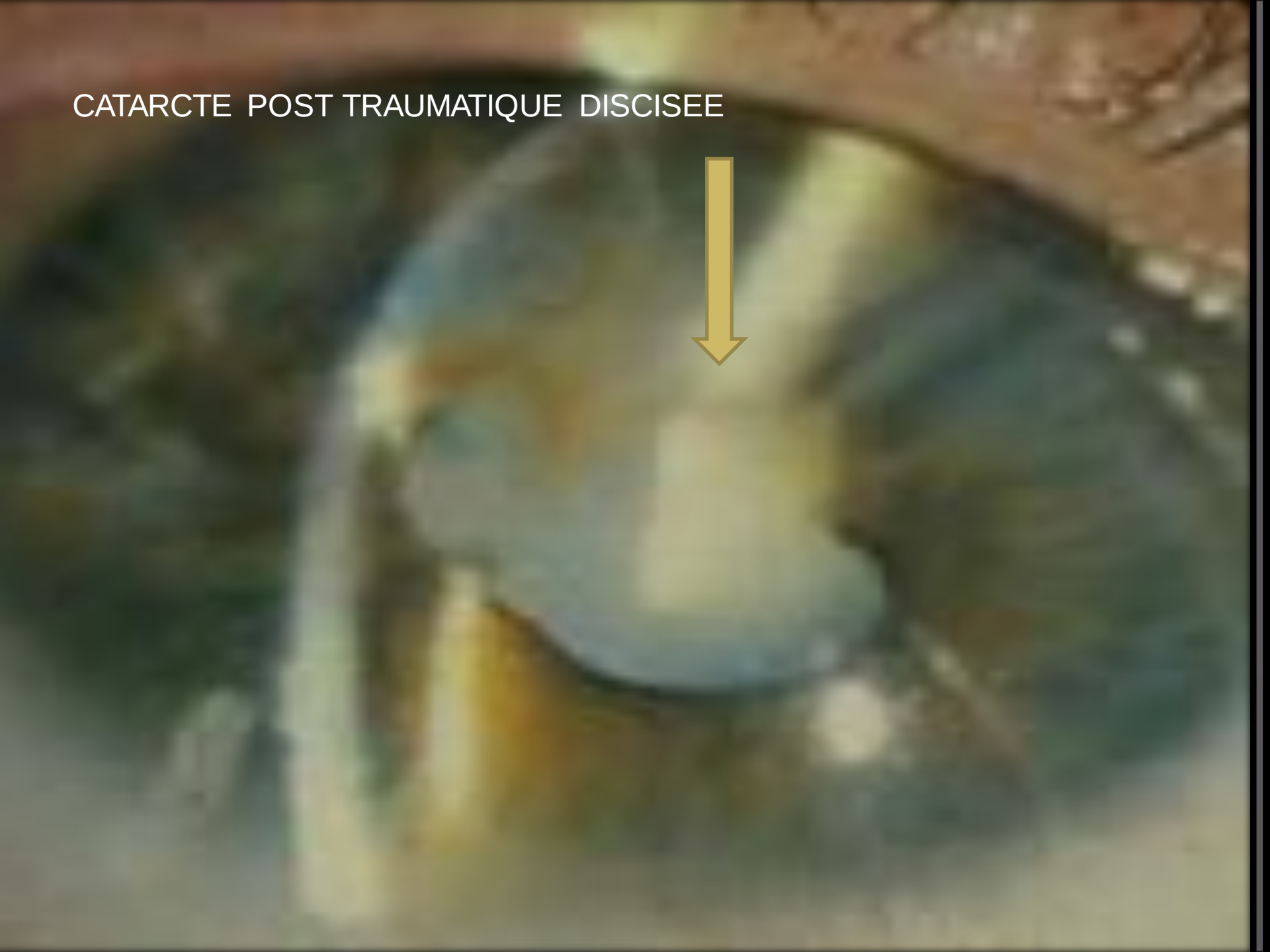

ECLAT DU GLOBE



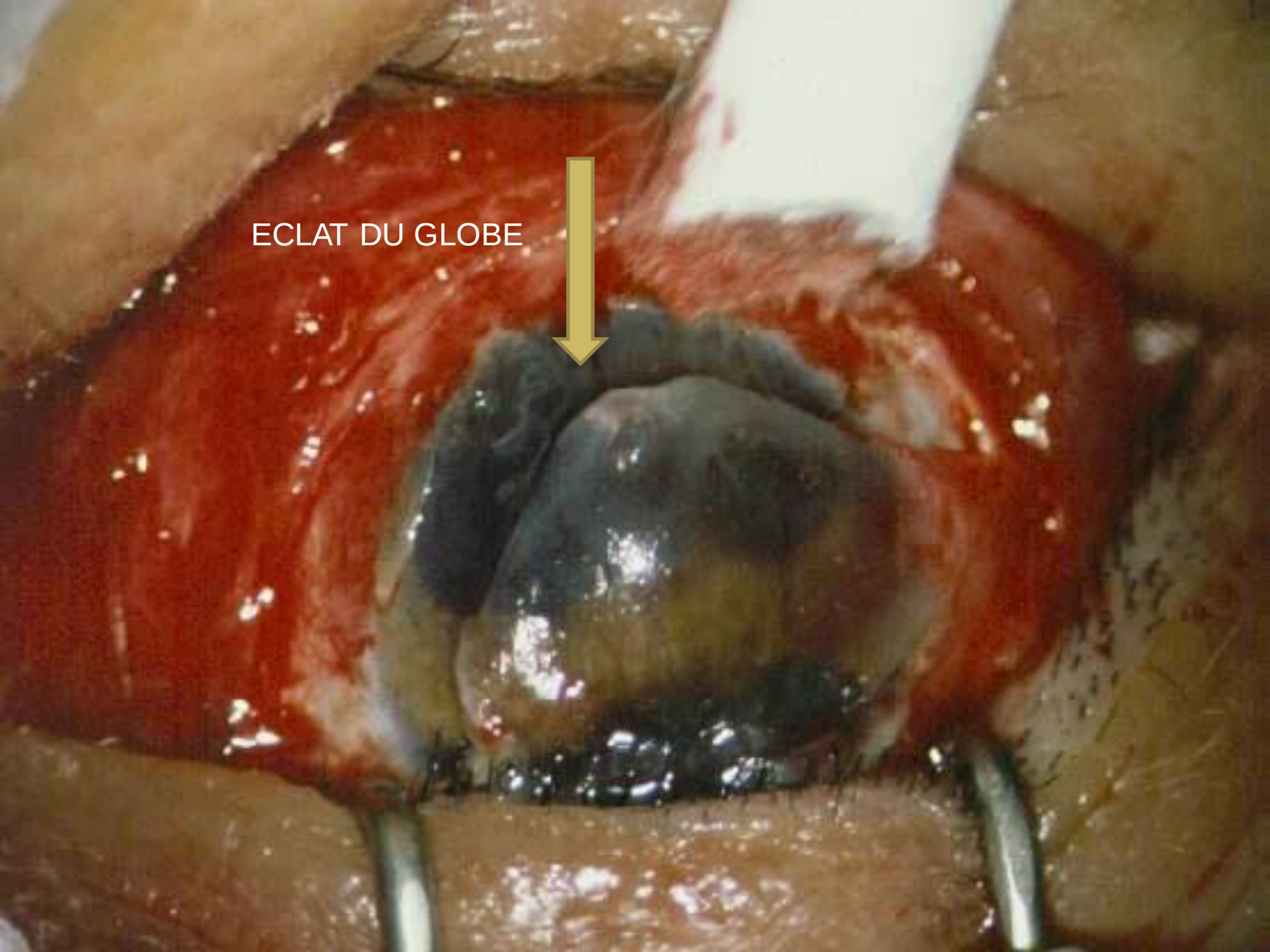

PLAN

- I. INTRODUCTION
- II. TRAUMATISME CONTUSIF
- III. TRAUMATISME
PERFORANT
- IV. **CEIO**
- V. BRULURES CHIMIQUES



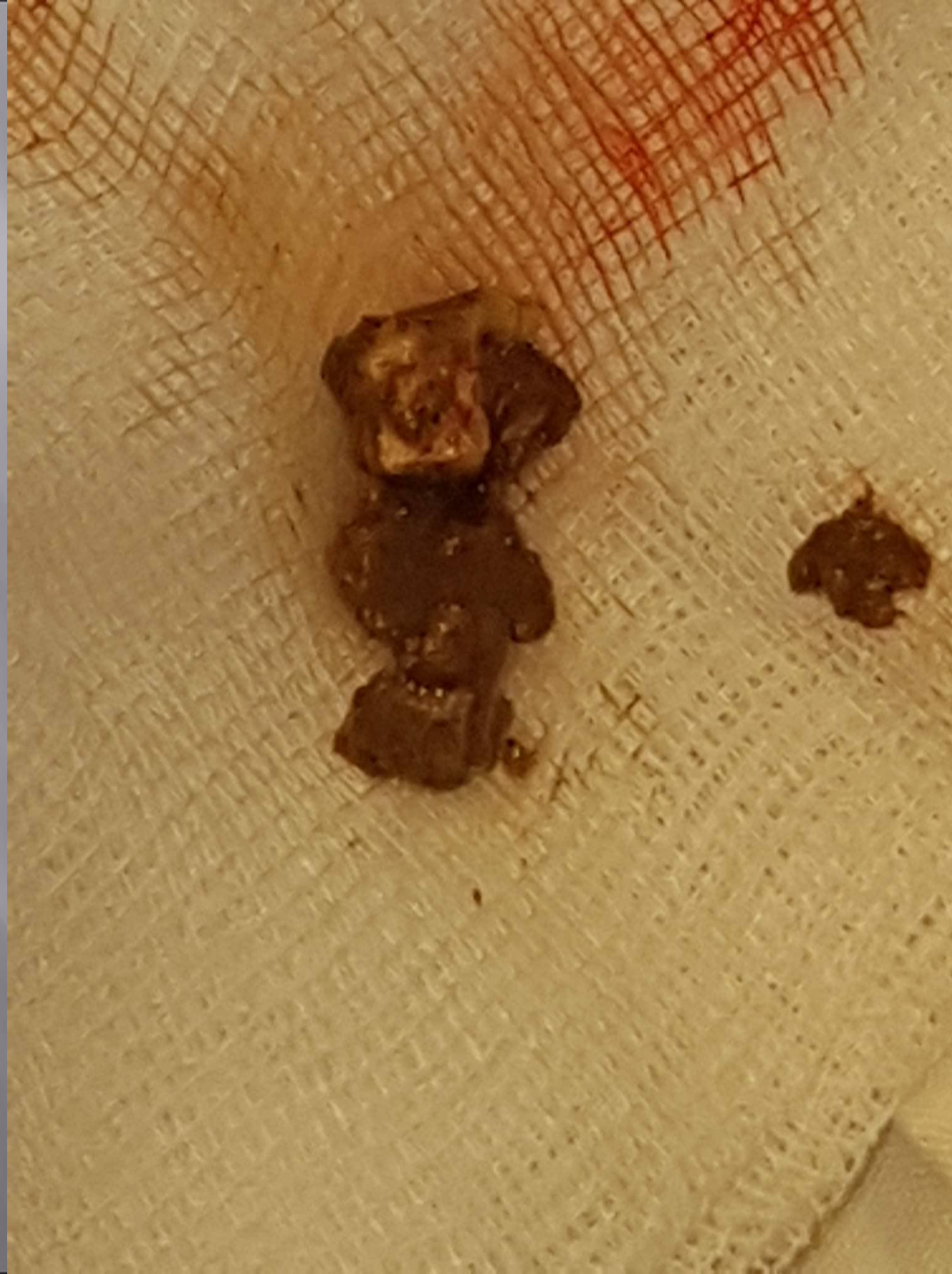

CORPS ETRANGER INTRACORNEEN



CORPS ETRANGER INTRACORNEEN



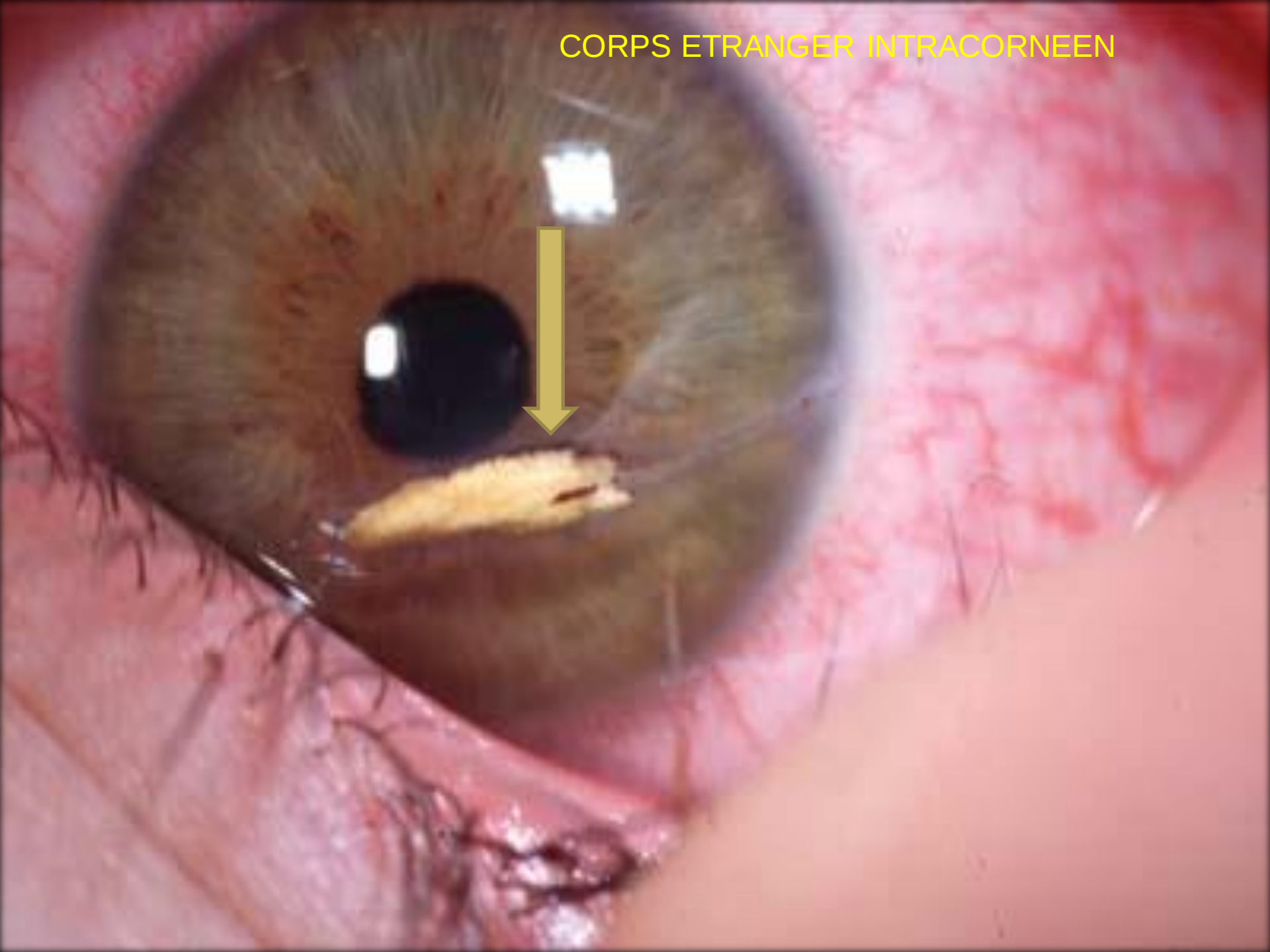

CORPS ETRANGER INTRA-IRIEN



CORPS ETRANGER
INTRACRISTALLINEEN



TROU IRIEN



CORPS ETRANGER
INTRACRISTALLINEEN



CORPS ETRANGER
INTRAVITREEN



CORPS ETRANGER
INTRAVITREEN



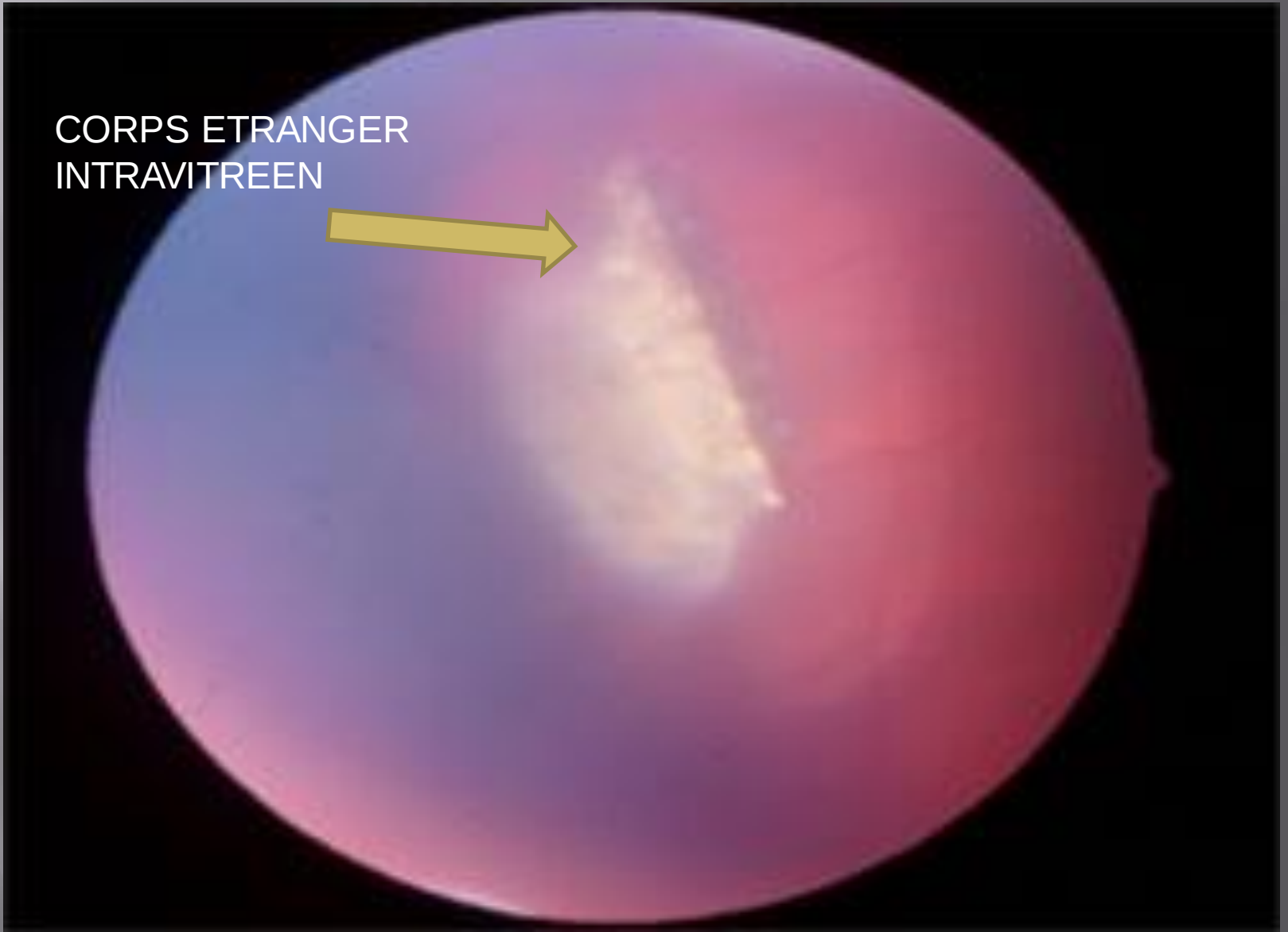

TDM OBJECTIVANT UN CORPS
ETRANGER INTRAOCULAIRE



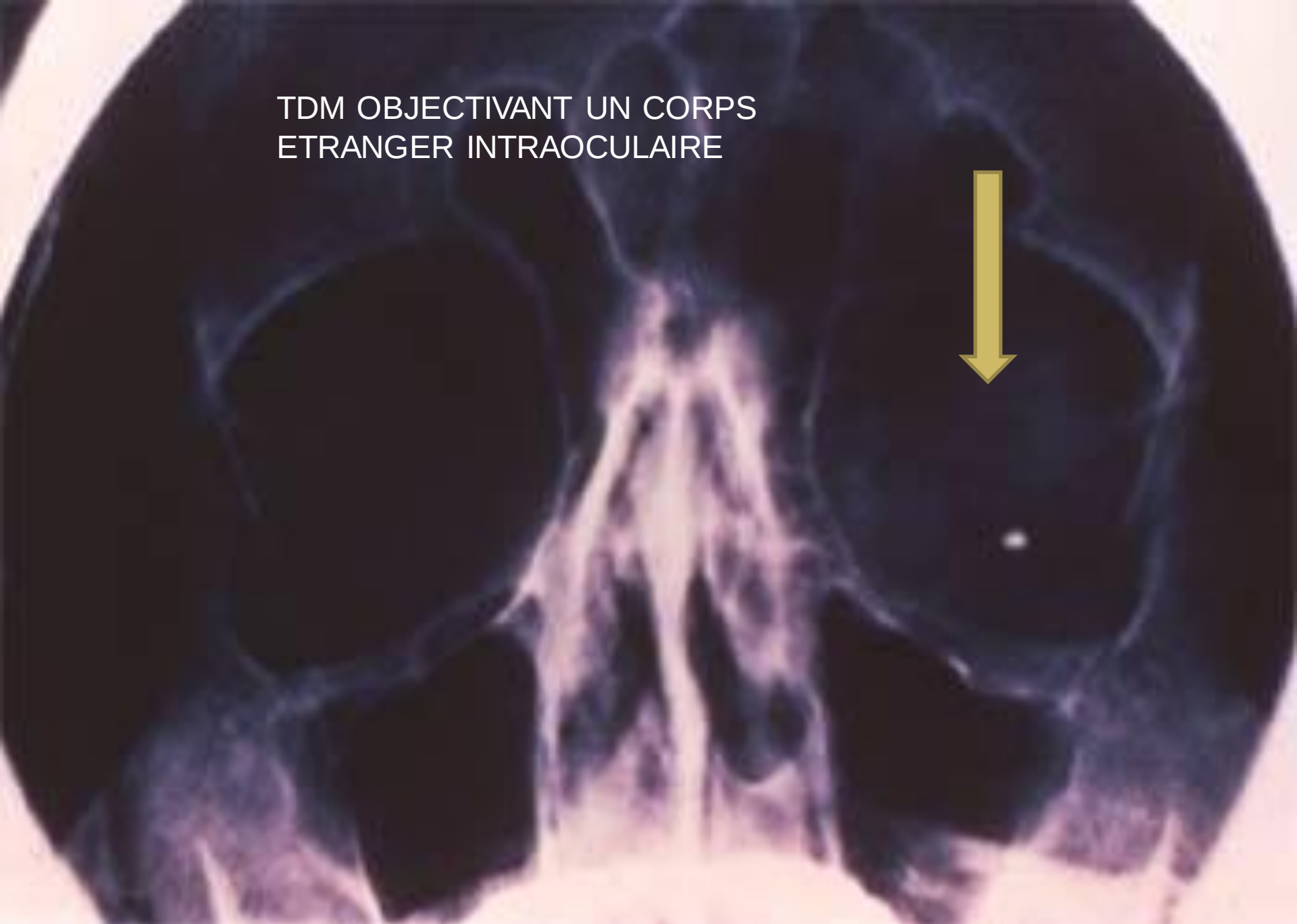

ECHO B OBJECTIVANT
UN CORPS ETRANGER
INTRAOCULAIRE

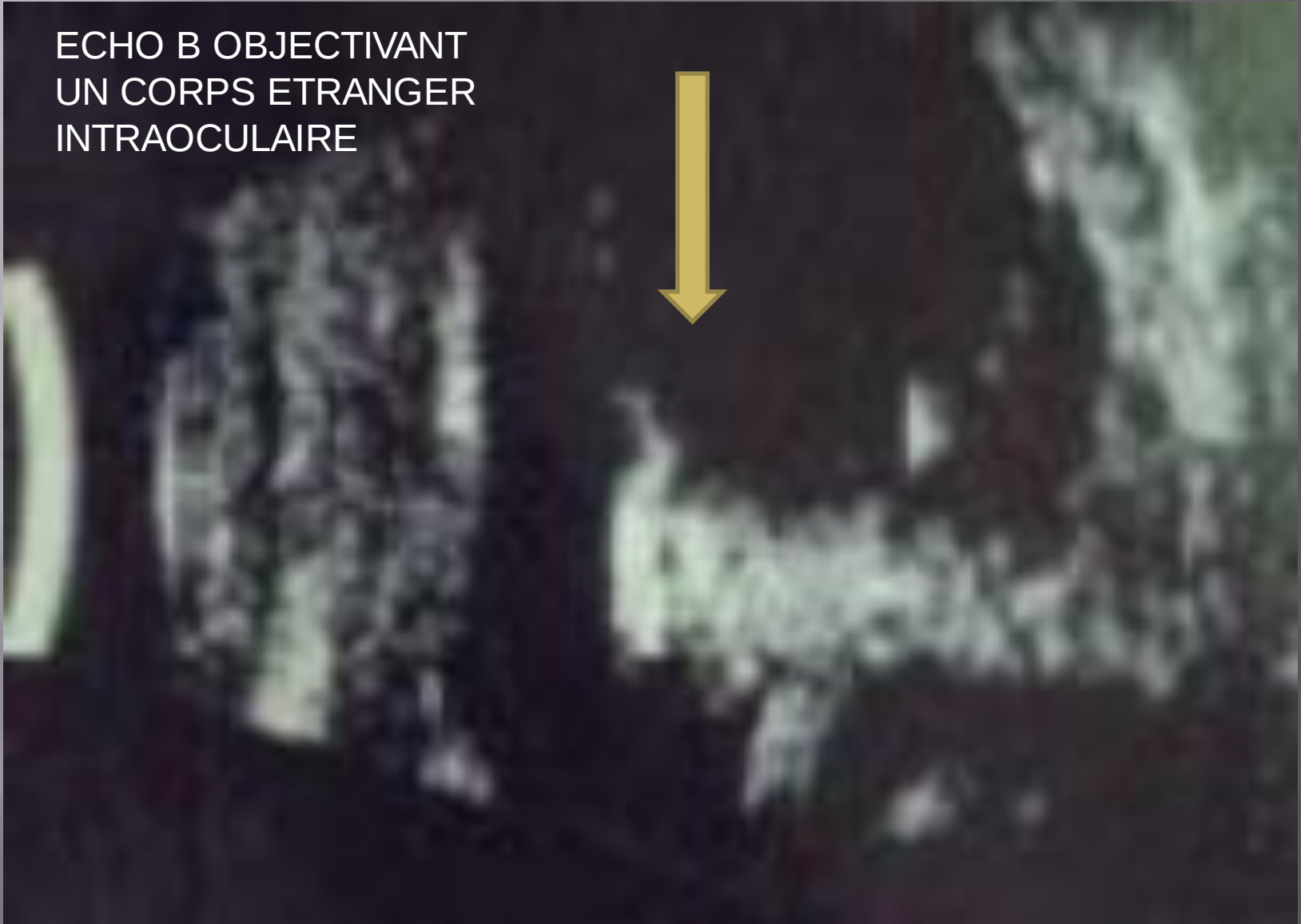

TDM OBJECTIVANT UN CORPS
ETRANGER INTRAOCULAIRE

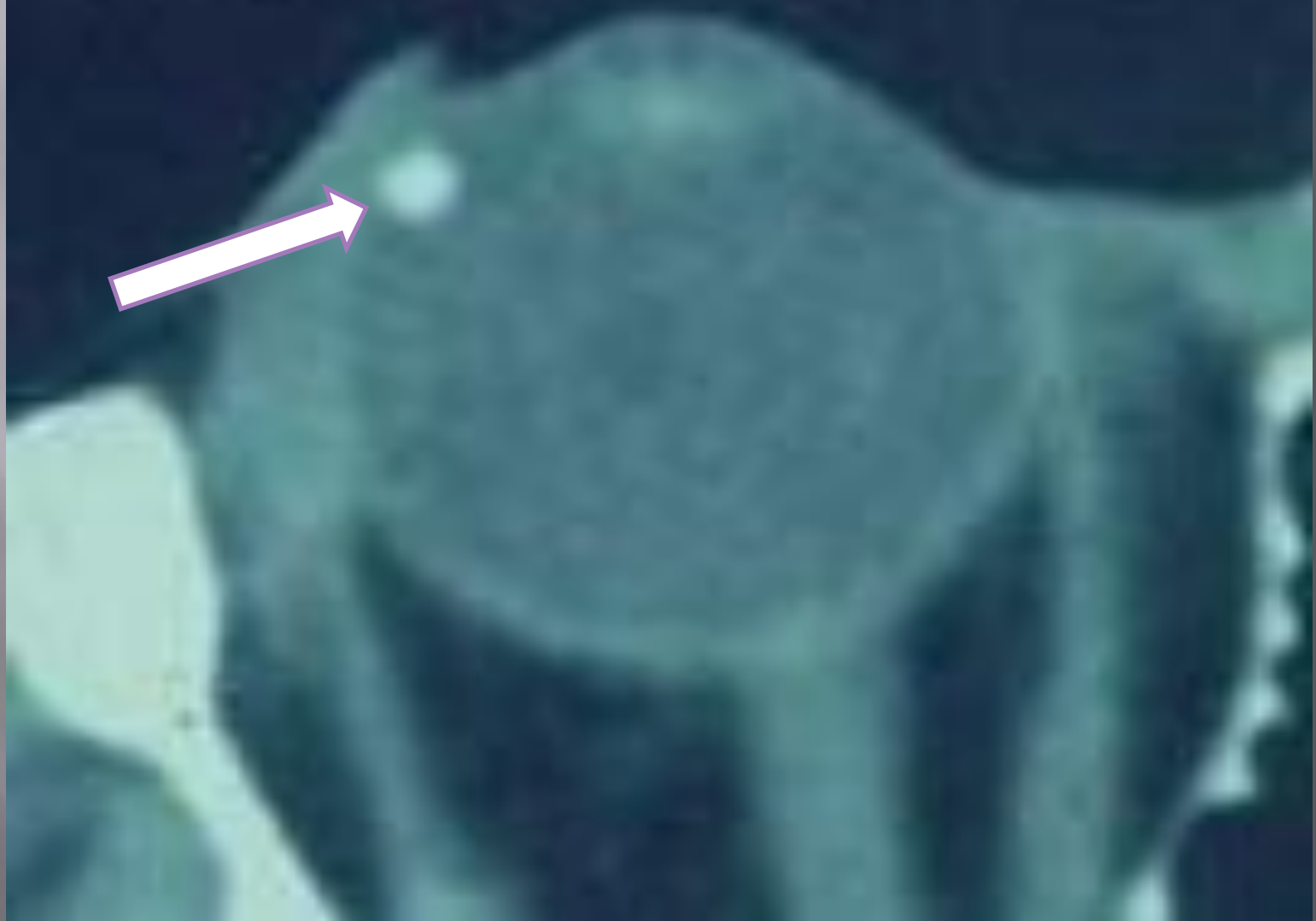

PLAN

- I. INTRODUCTION
- II. TRAUMATISME CONTUSIF
- III. TRAUMATISME
PERFORANT
- IV. CEIO
- V. **BRULURES CHIMIQUES**



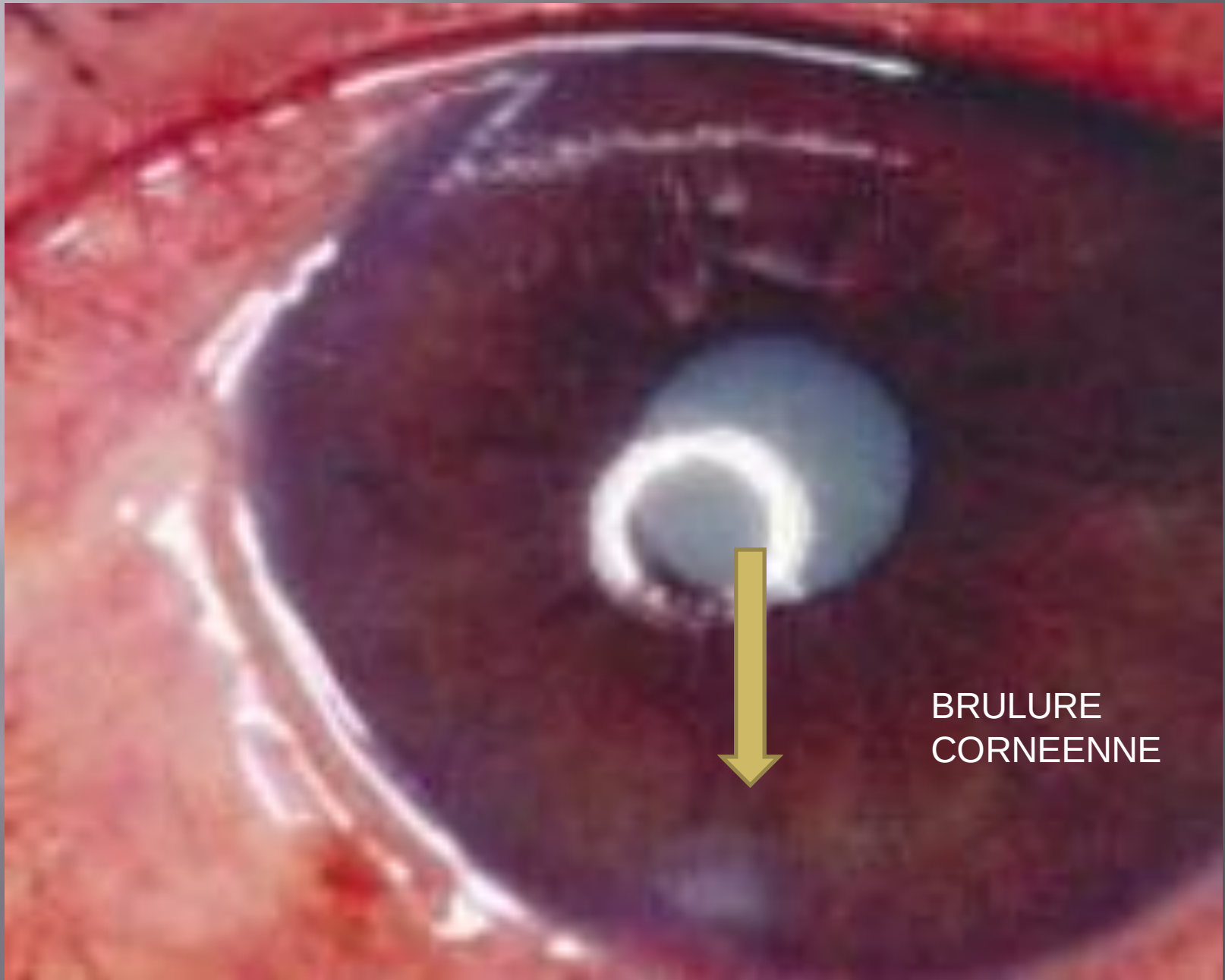

BRULURE
CORNEENNE



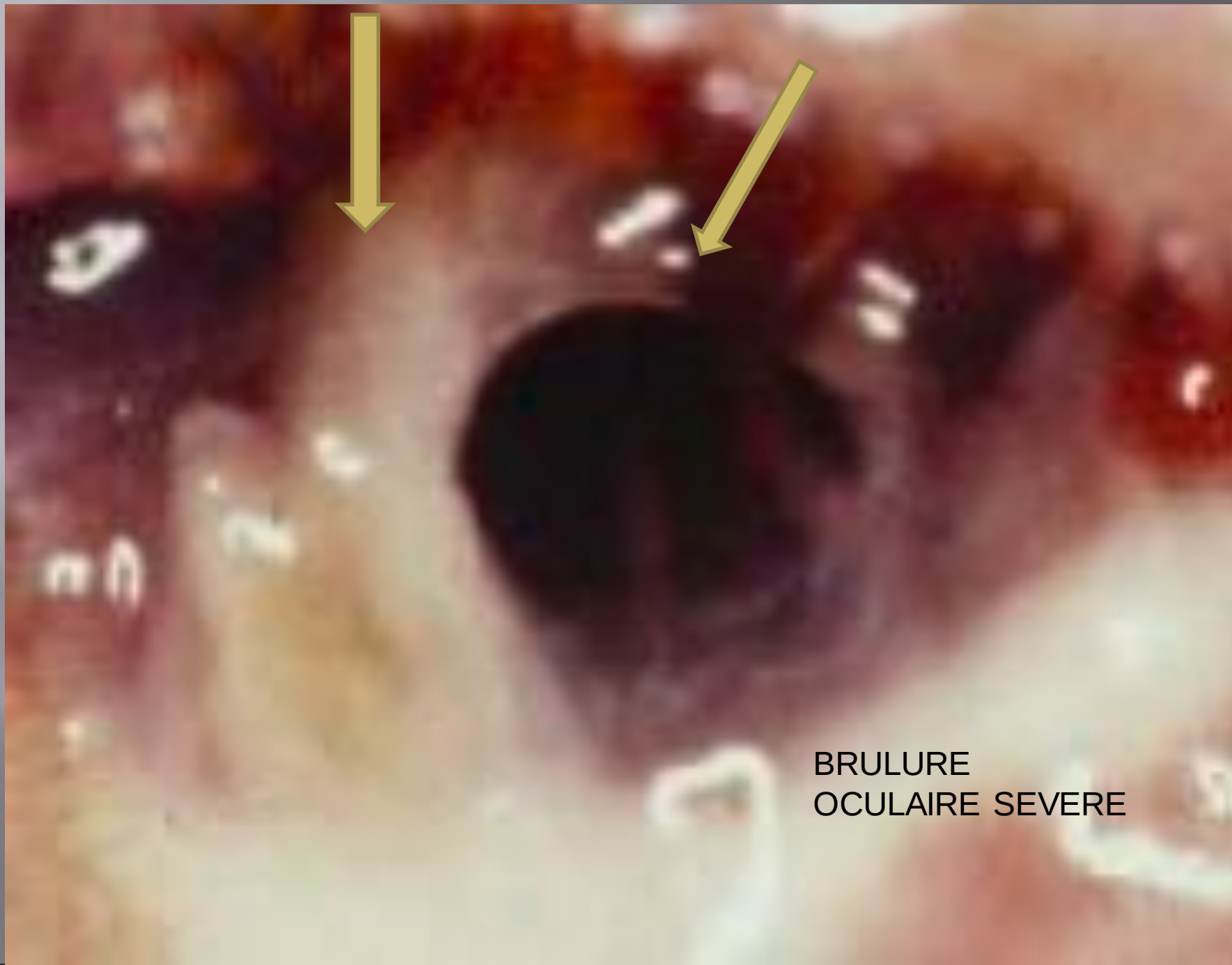

BRULURE
OCULAIRE SEVERE

REFERENCES ICONOGRAPHIQUE:

Pr P GAIN (CHU SAINTE ETIENNE FRANCE)

Dr N BENMERZOUGA MAHFOUDI (CHU ANNABA ALGERIE)